
Pattern	Key
	<p>Skeletal element is preserved; white indicates skeletal element is missing</p>
	<p>Pathological changes attributed to scurvy or rickets and/or scurvy as indicated in the differential diagnosis</p>
	<p>Systemic subperiosteal new bone formation attributed to infection</p>
	<p>Expansive porotic lesions indicative of anemia</p>
	<p>Osteoblastic or osteoclastic pathological changes attributed to infectious disease (not subperiosteal new bone formation)</p>
	<p>Red pathological distributions indicate that the pathology is on a surface of the skeletal element not visible in the diagram, e.g. the posterior surface, plantar surface, medial surface, visceral surface etc.</p>

Paso a Desnivel  
Box 119 Burial 21



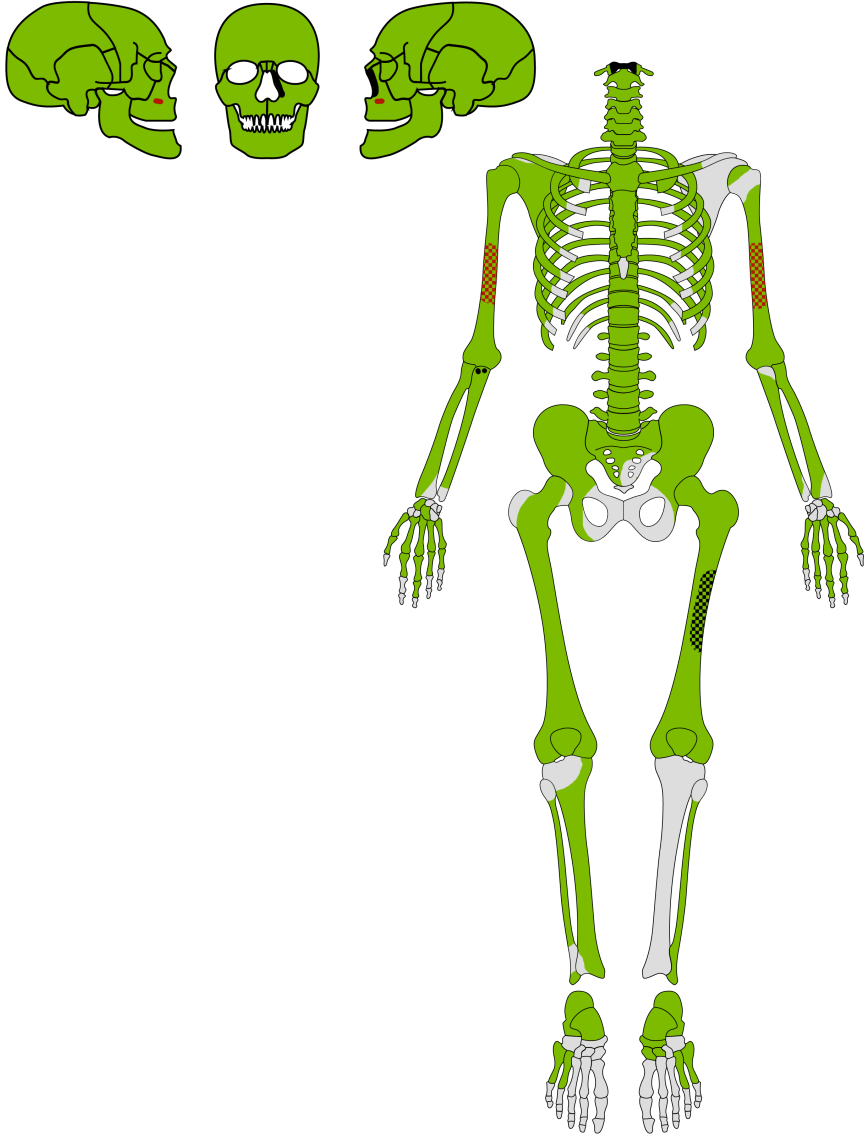

Paso a Desnivel  
Box 120 Burial 23

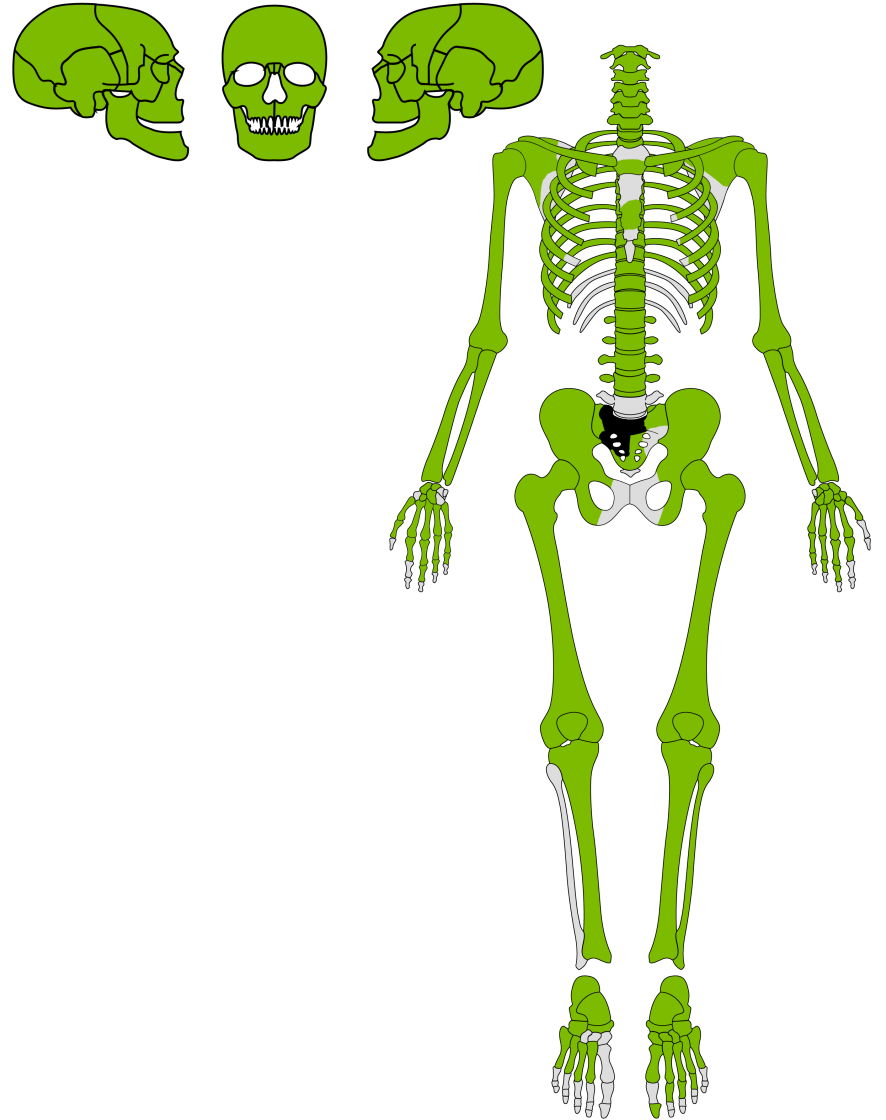

Paso a Desnivel  
Box 121 Burial 24



Paso a Desnivel  
Box 121 Burial 25



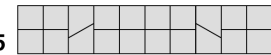

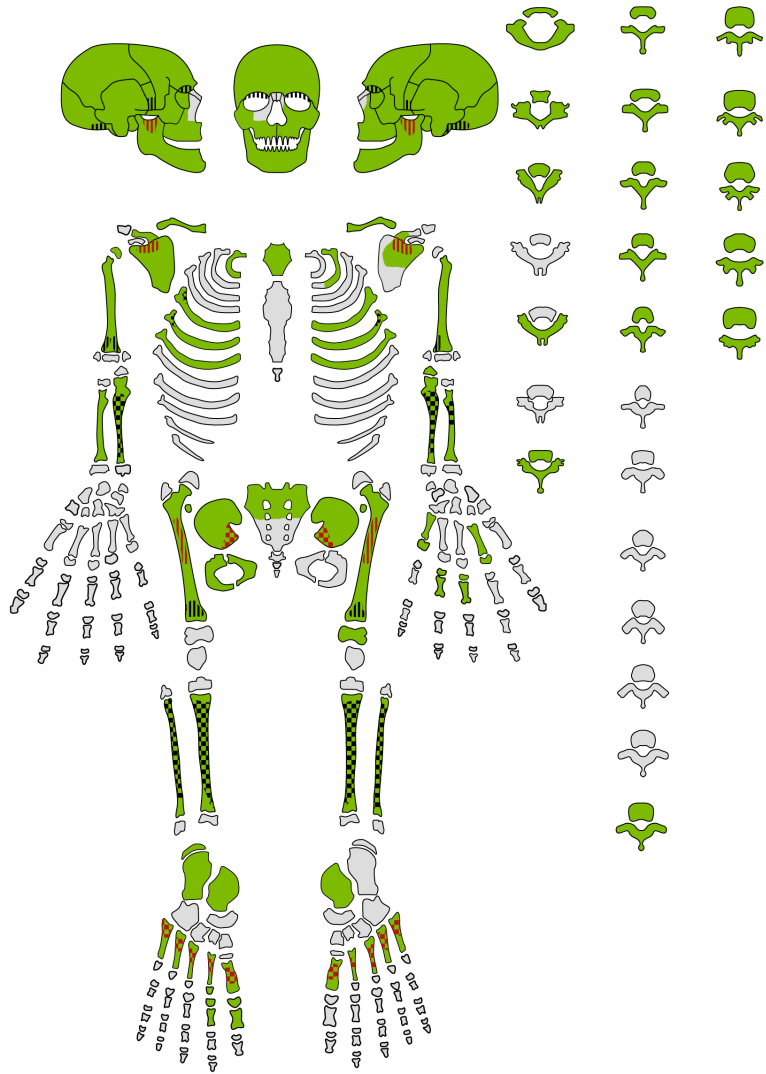

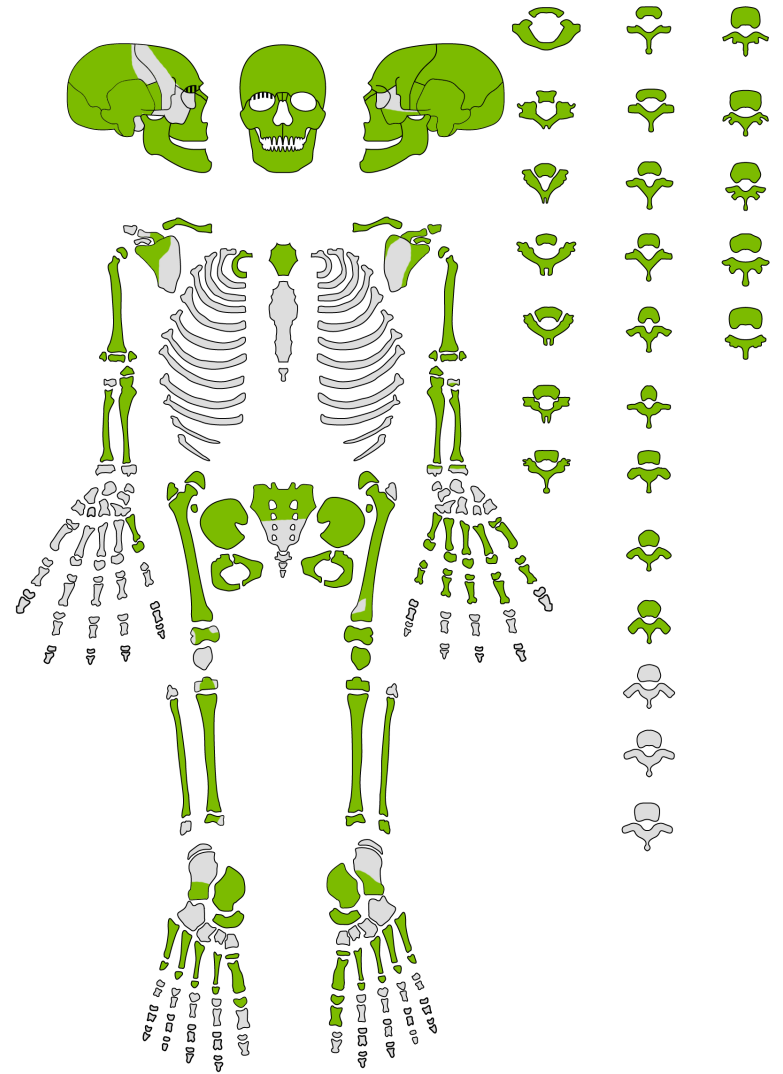

Paso a Desnivel  
Box 122 Burial 26



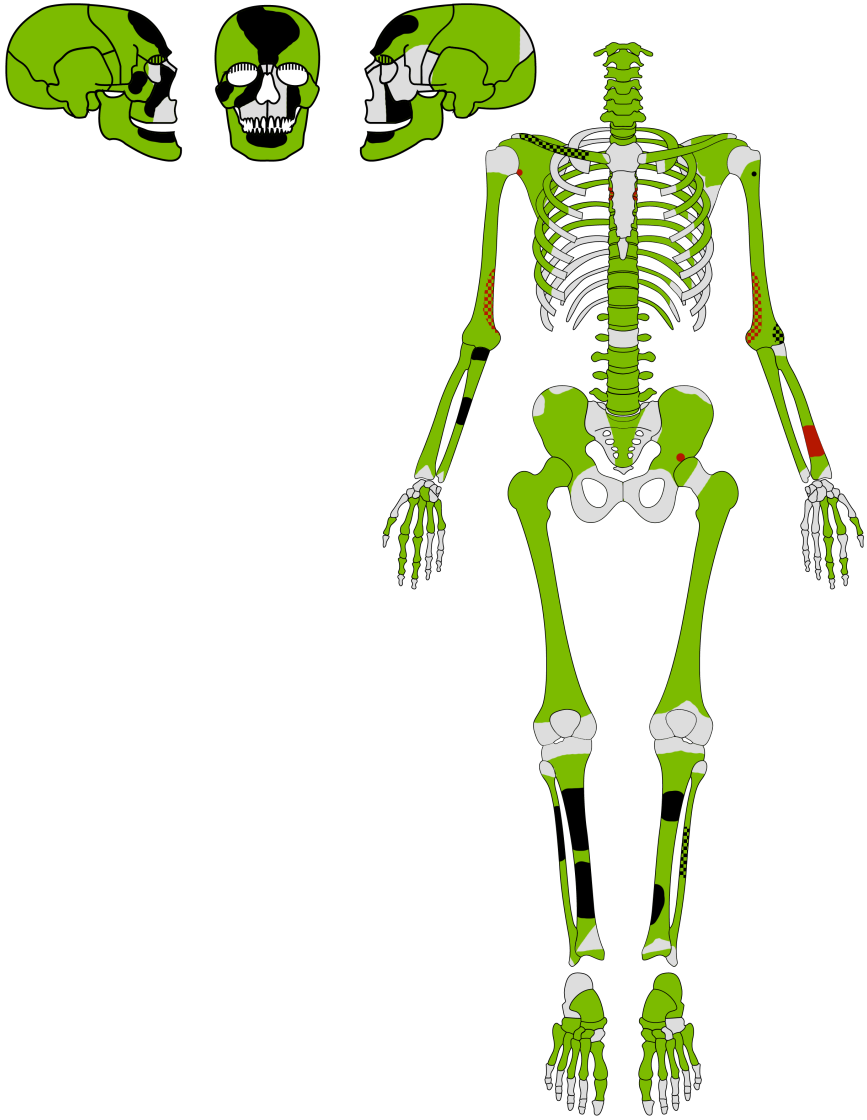

Paso a Desnivel  
Box 122 Burial 30



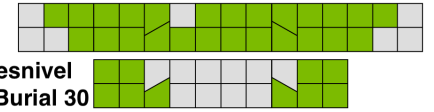

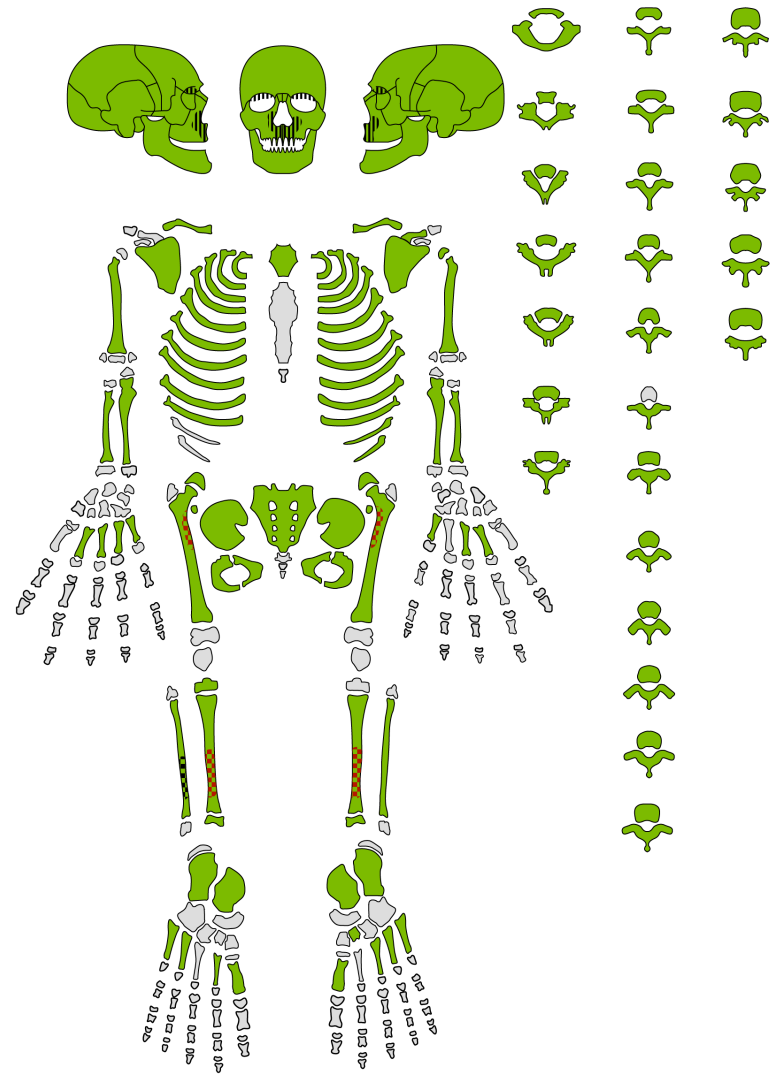

Paso a Desnivel  
Box 123 Burial 28

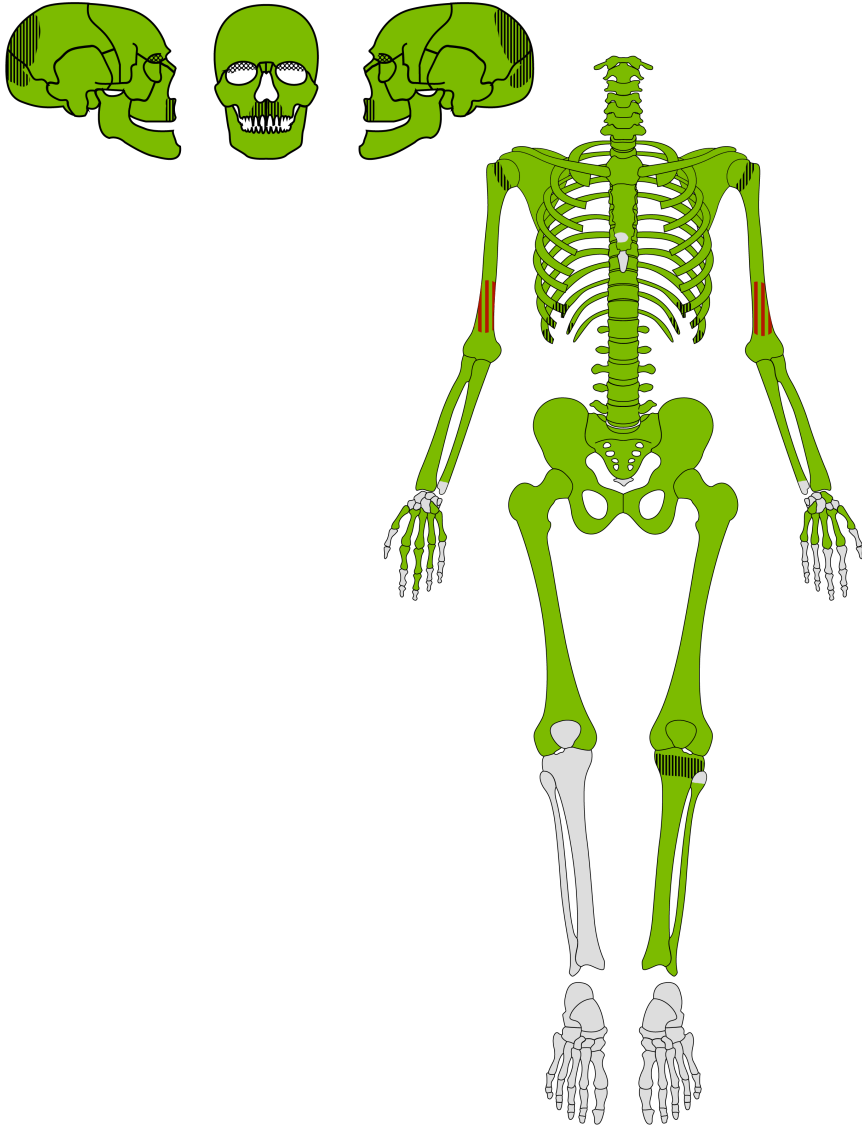

Paso a Desnivel  
Box 123 Burial 29

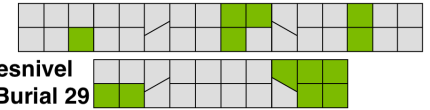

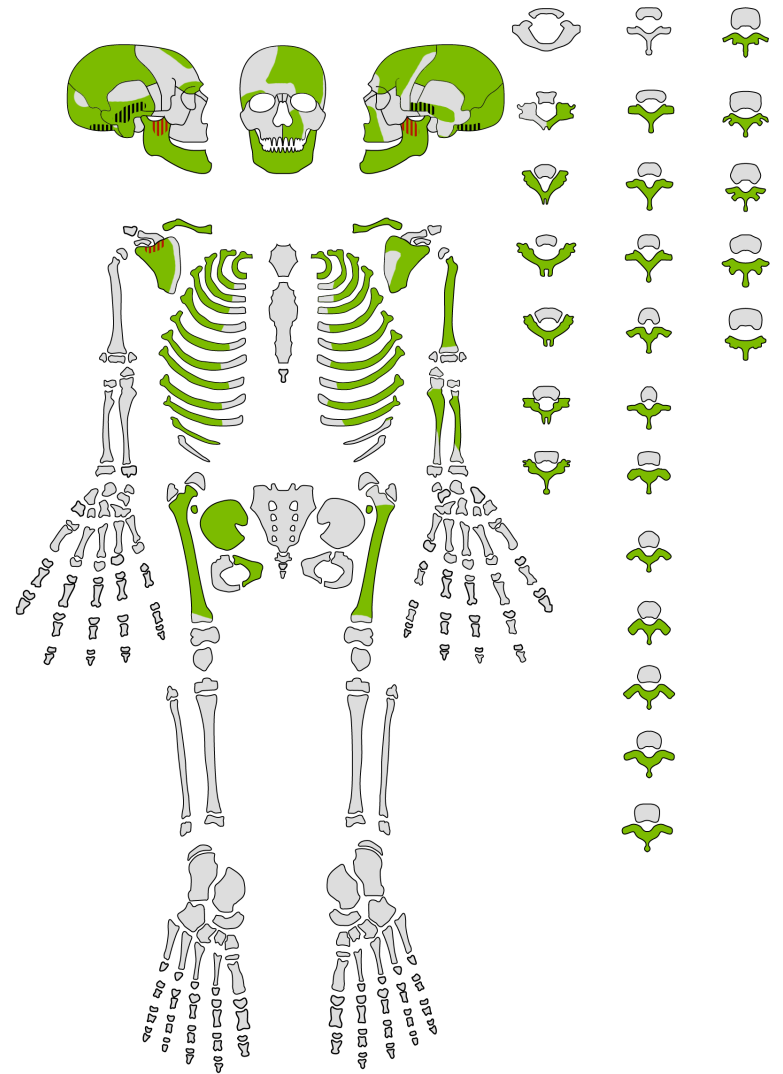

Paso a Desnivel  
Box 124 Burial 32



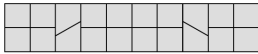

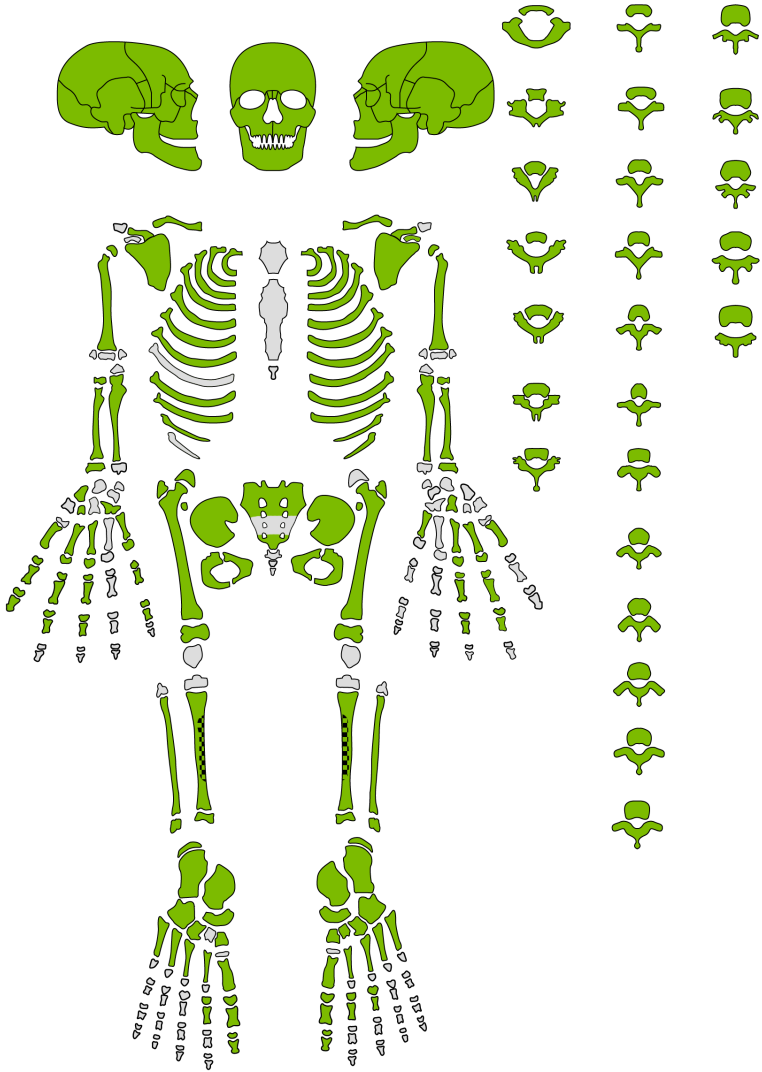

Paso a Desnivel  
Box 124 Burial 33



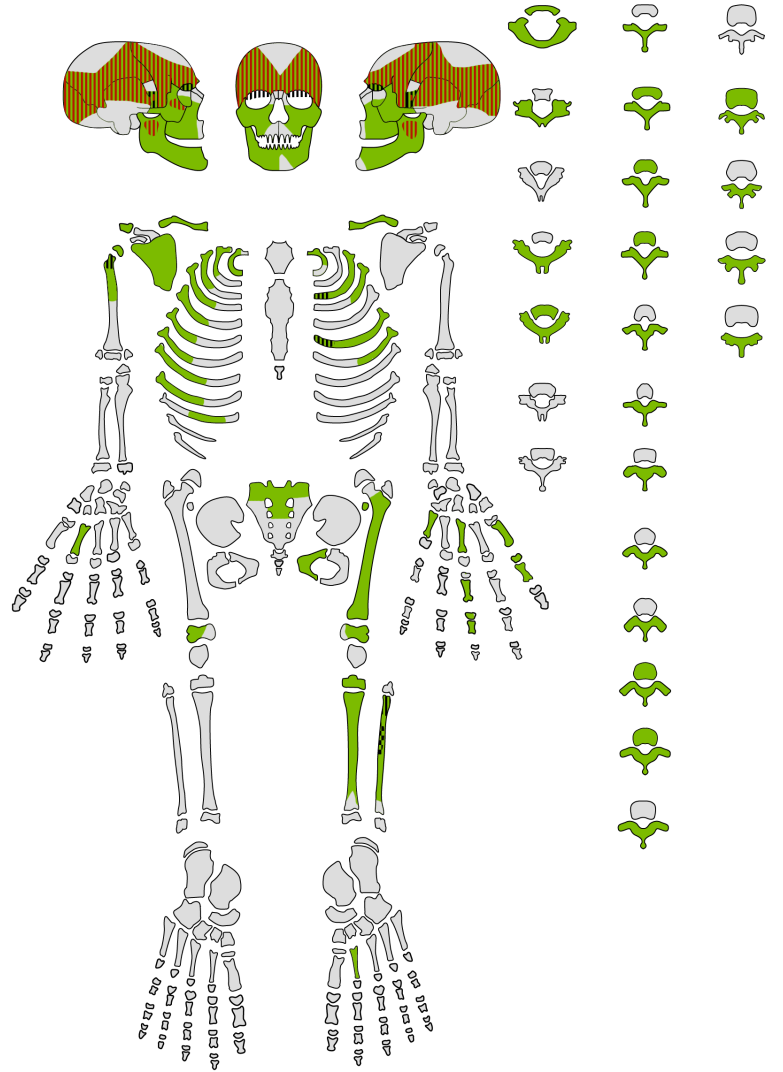

Paso a Desnivel  
Box 125 Burial 31



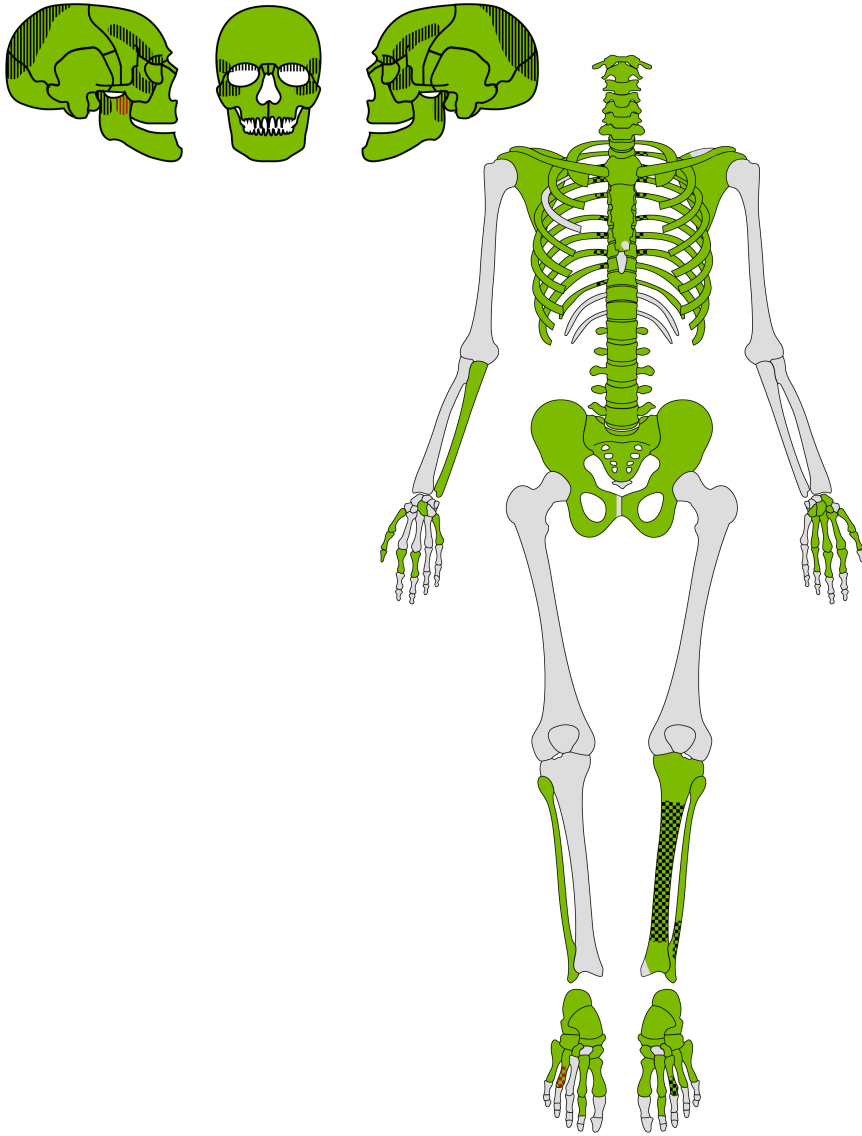

Paso a Desnivel  
Box 125 Burial 35



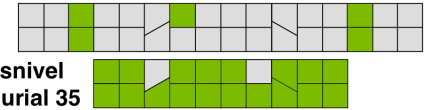

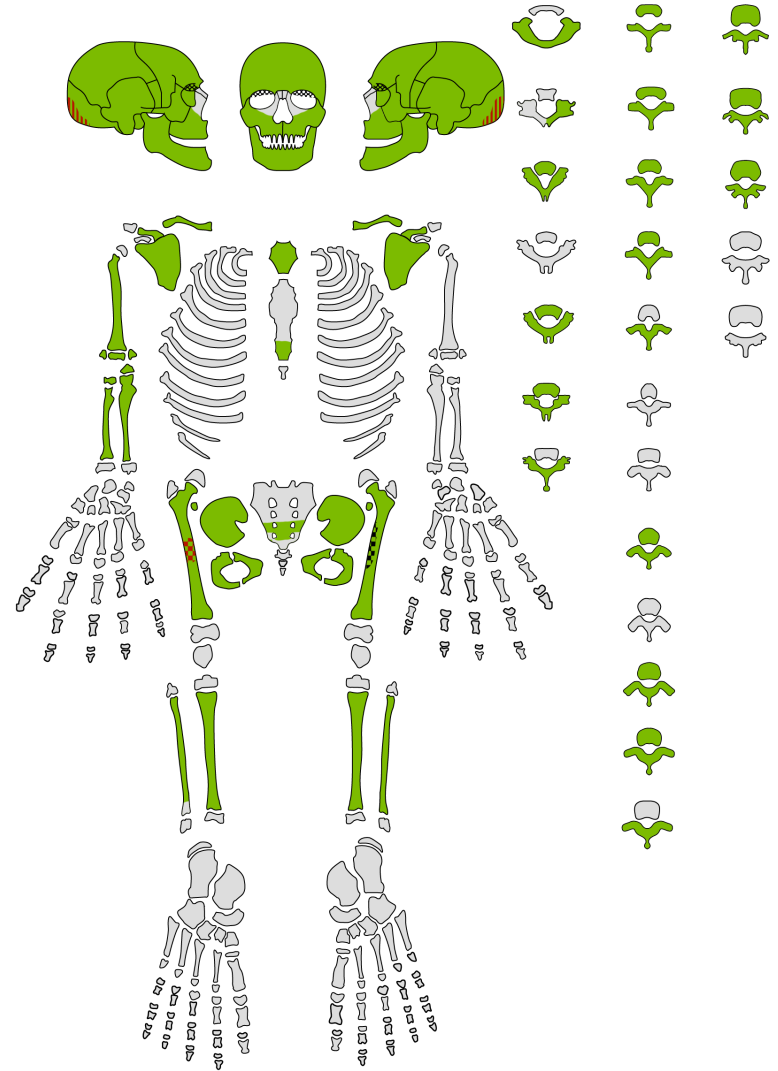

Paso a Desnivel  
Box 126 Burial 36



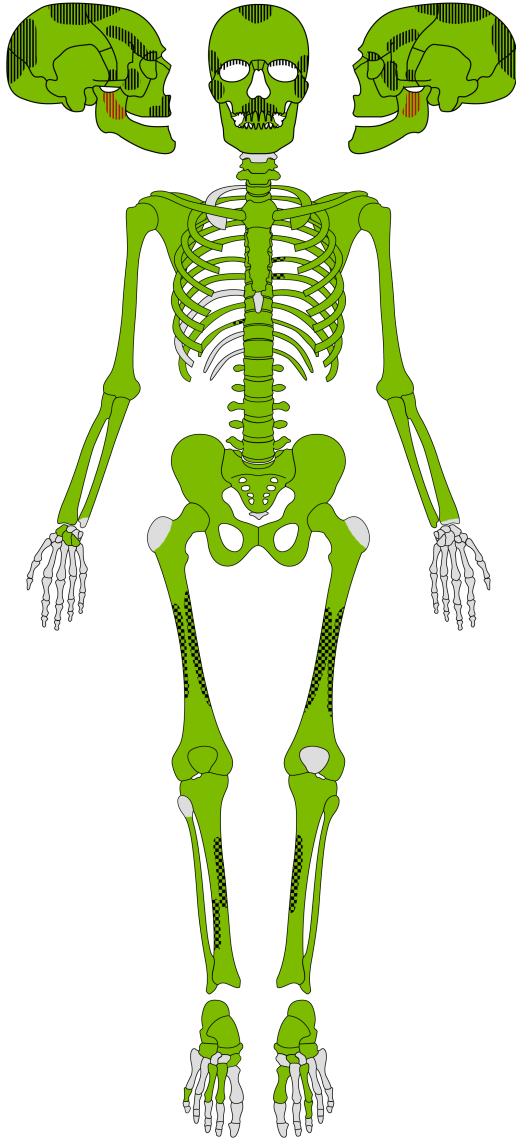

Paso a Desnivel  
Box 126 Burial 37



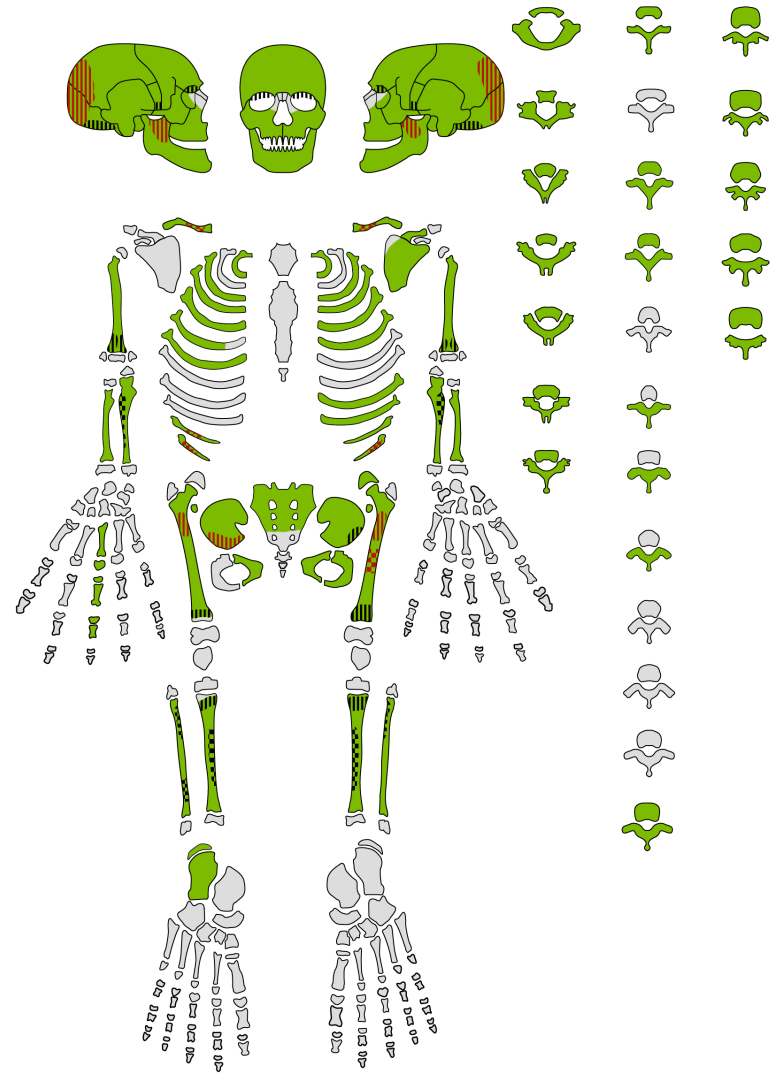

Paso a Desnivel  
Box 127 Burial 39  
adolescent



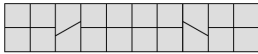

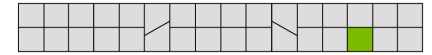

Paso a Desnivel  
Box 127 Burial 39  
child



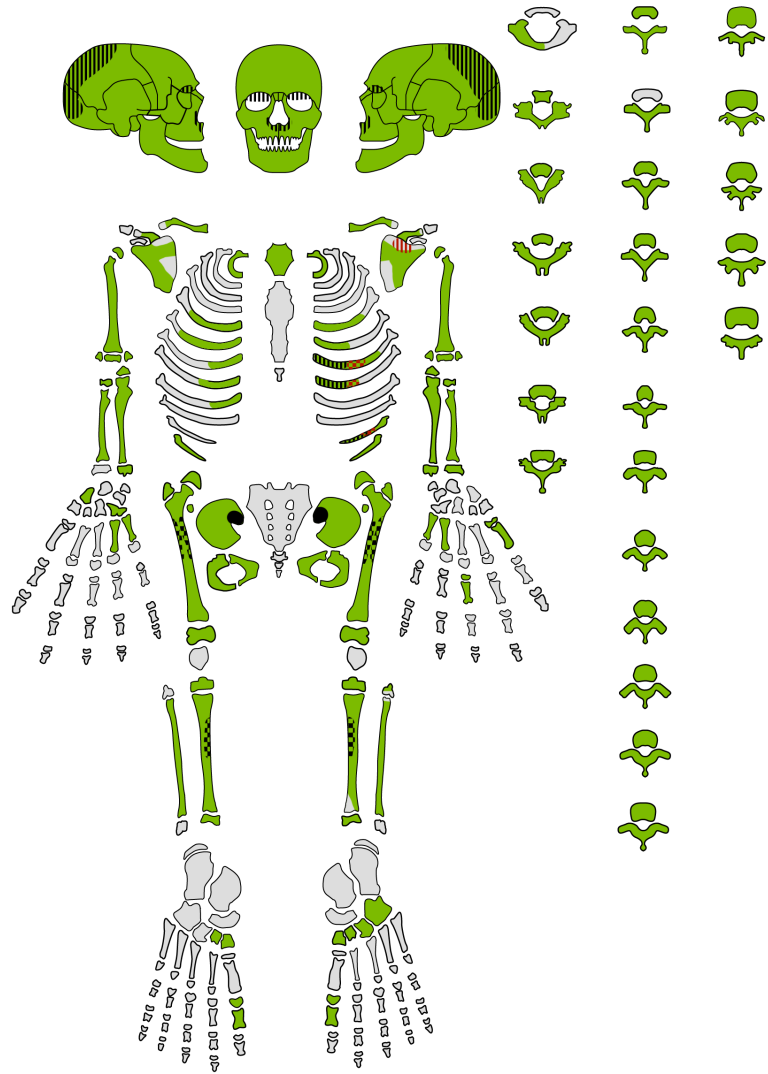

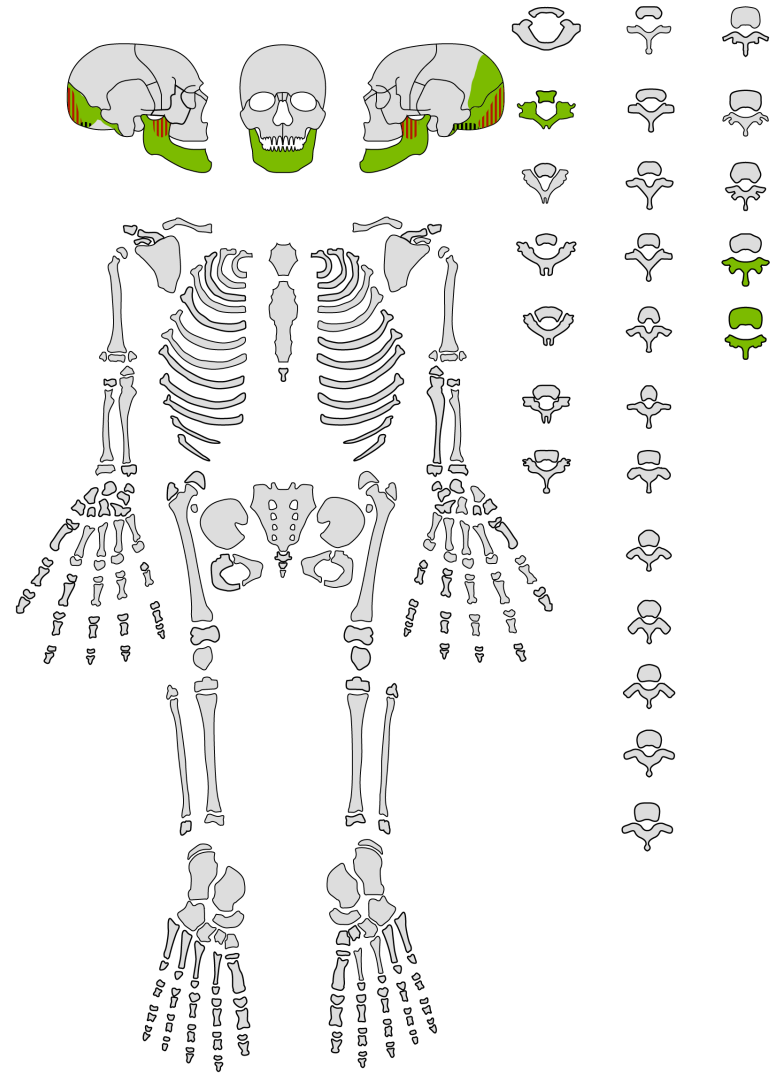

Paso a Desnivel  
Box 128 Burial 40

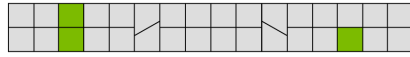

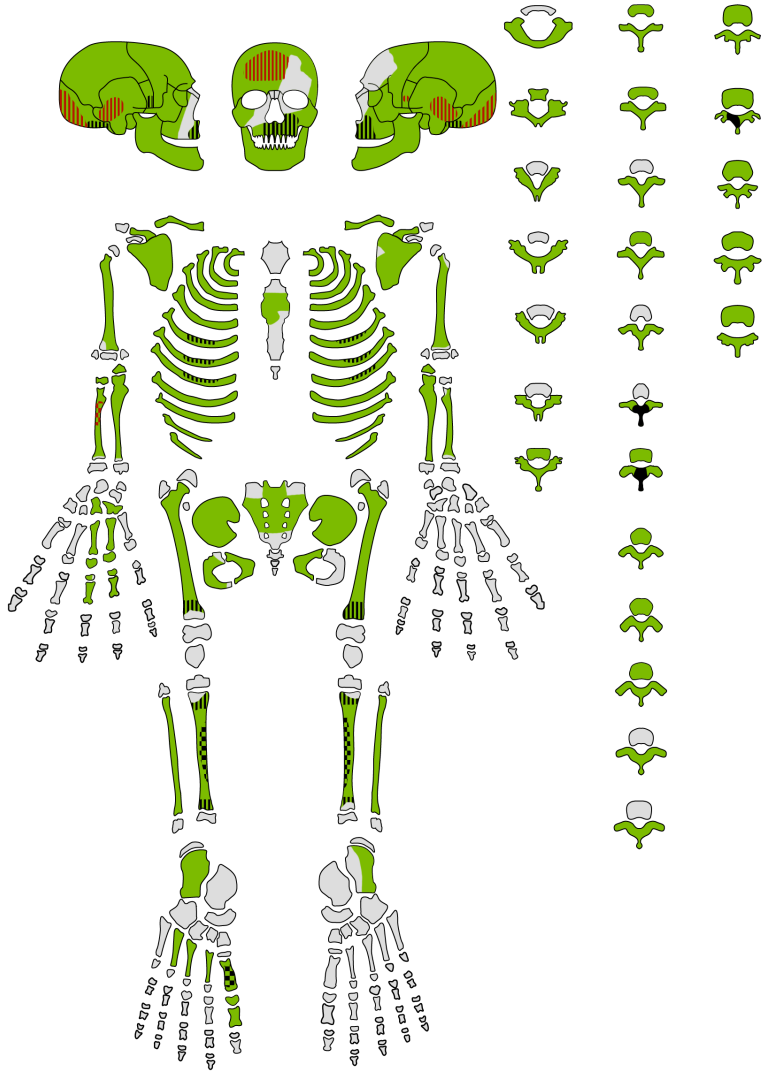

Paso a Desnivel  
Box 128 Burial 41

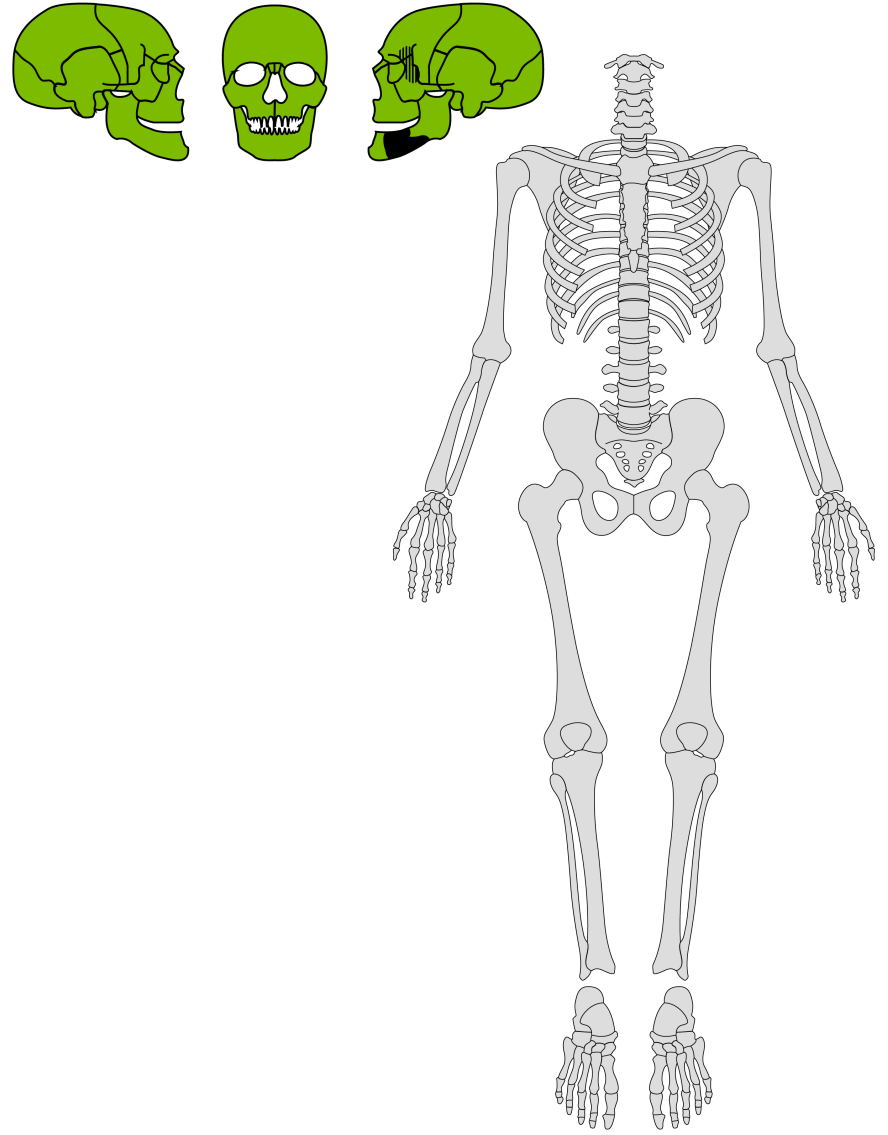

Paso a Desnivel  
Box 128 Burial 42



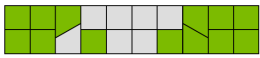

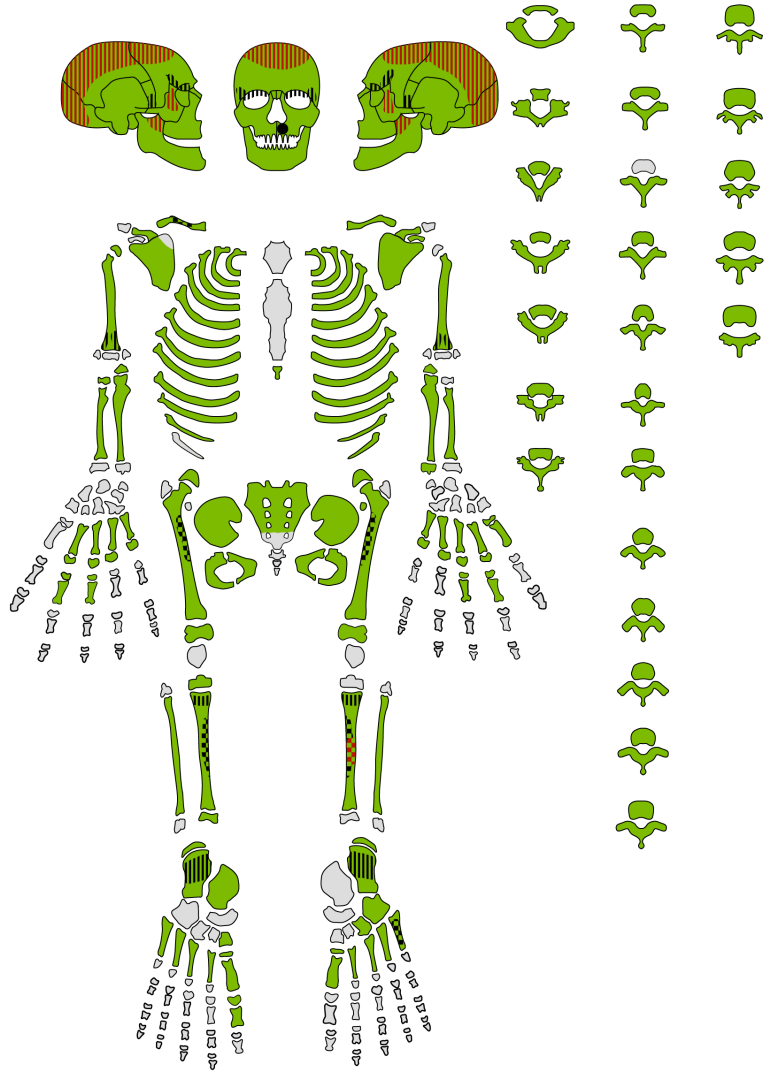

Paso a Desnivel  
Box 129 Burial 43



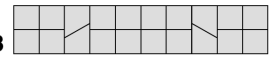

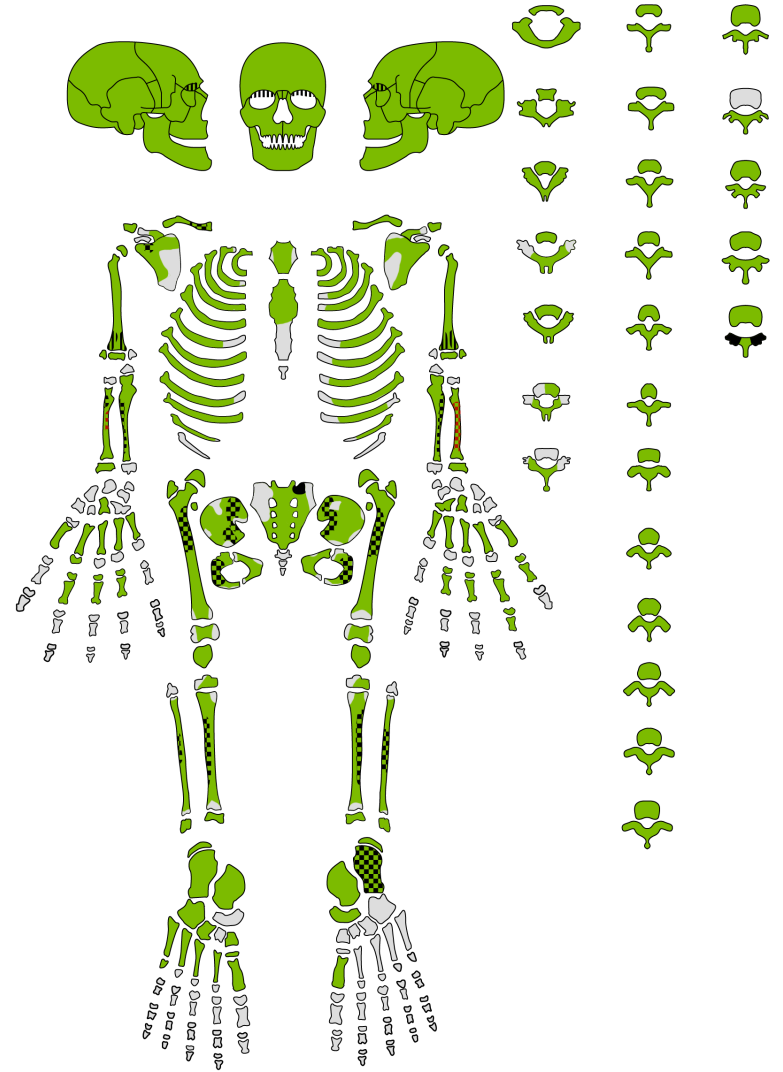

Paso a Desnivel  
Box 130 Burial 45



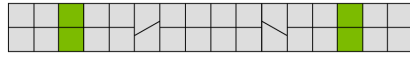

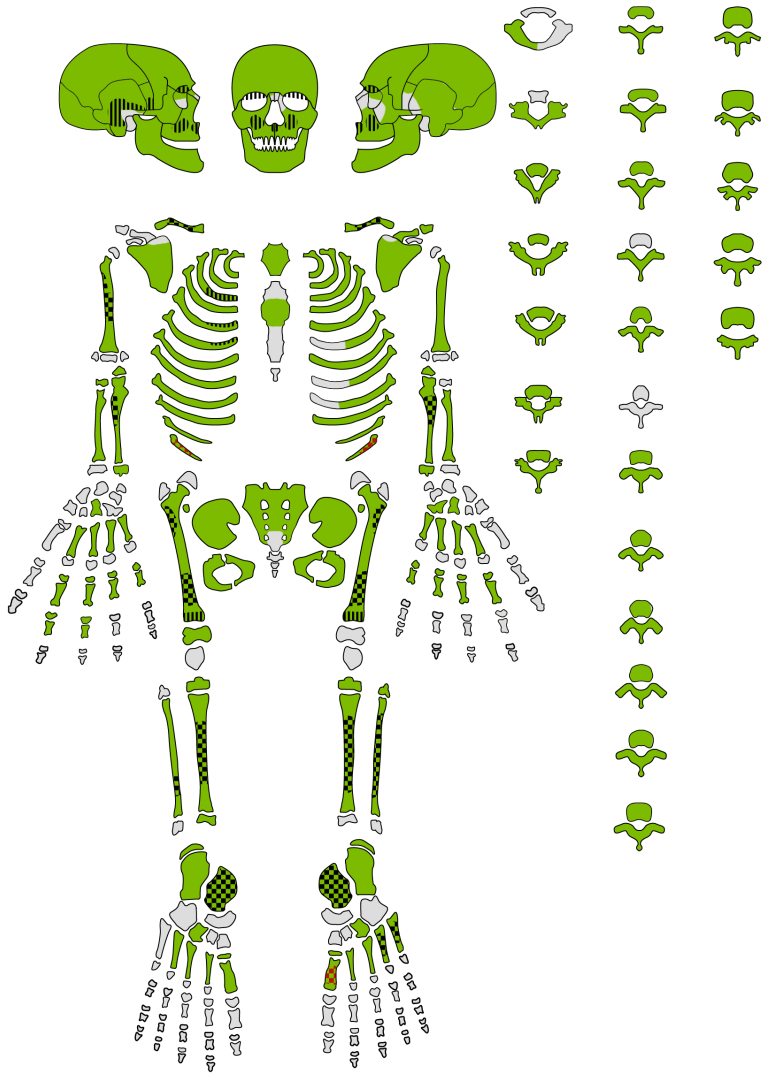

Paso a Desnivel  
Box 130 Burial 46

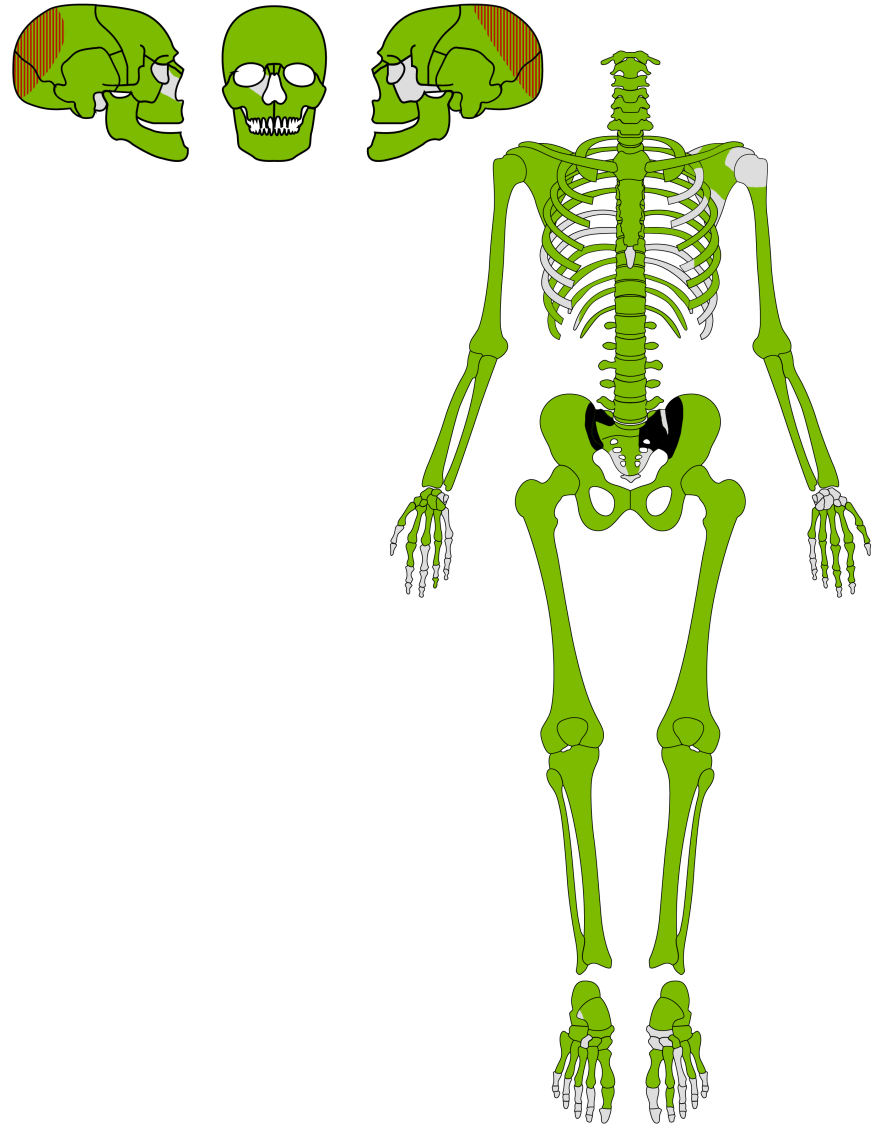

Paso a Desnivel  
Box 131 Burial 47

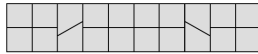

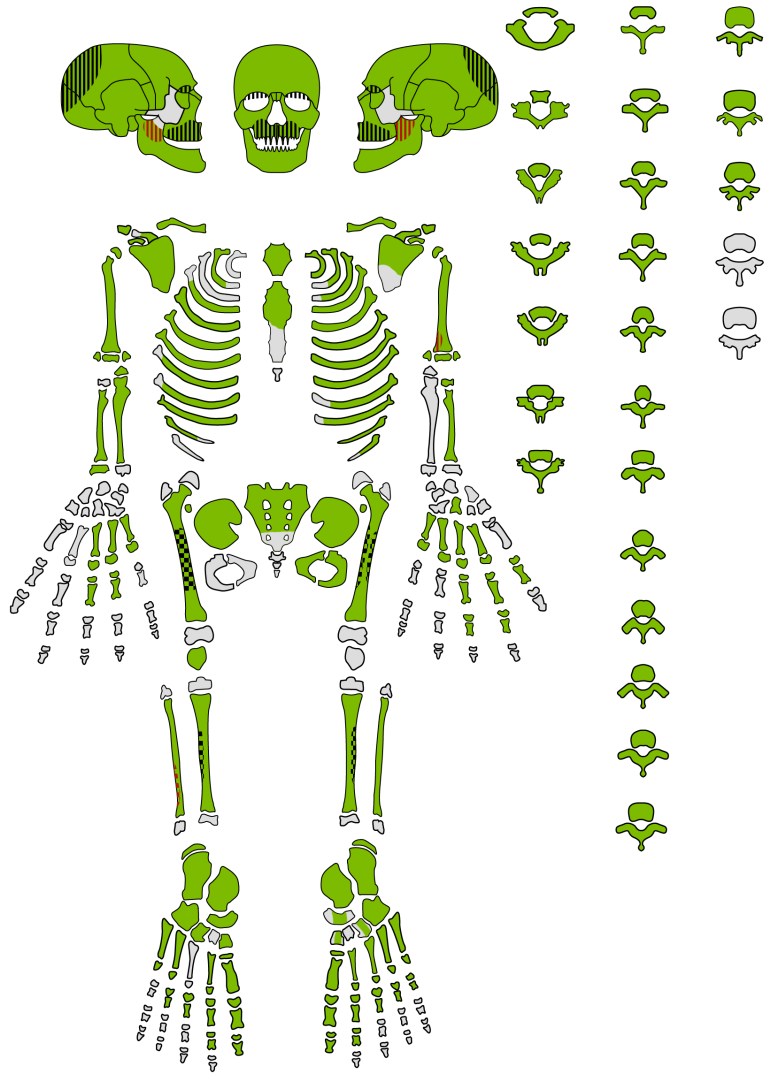

Paso a Desnivel  
Box 132 Burial 48

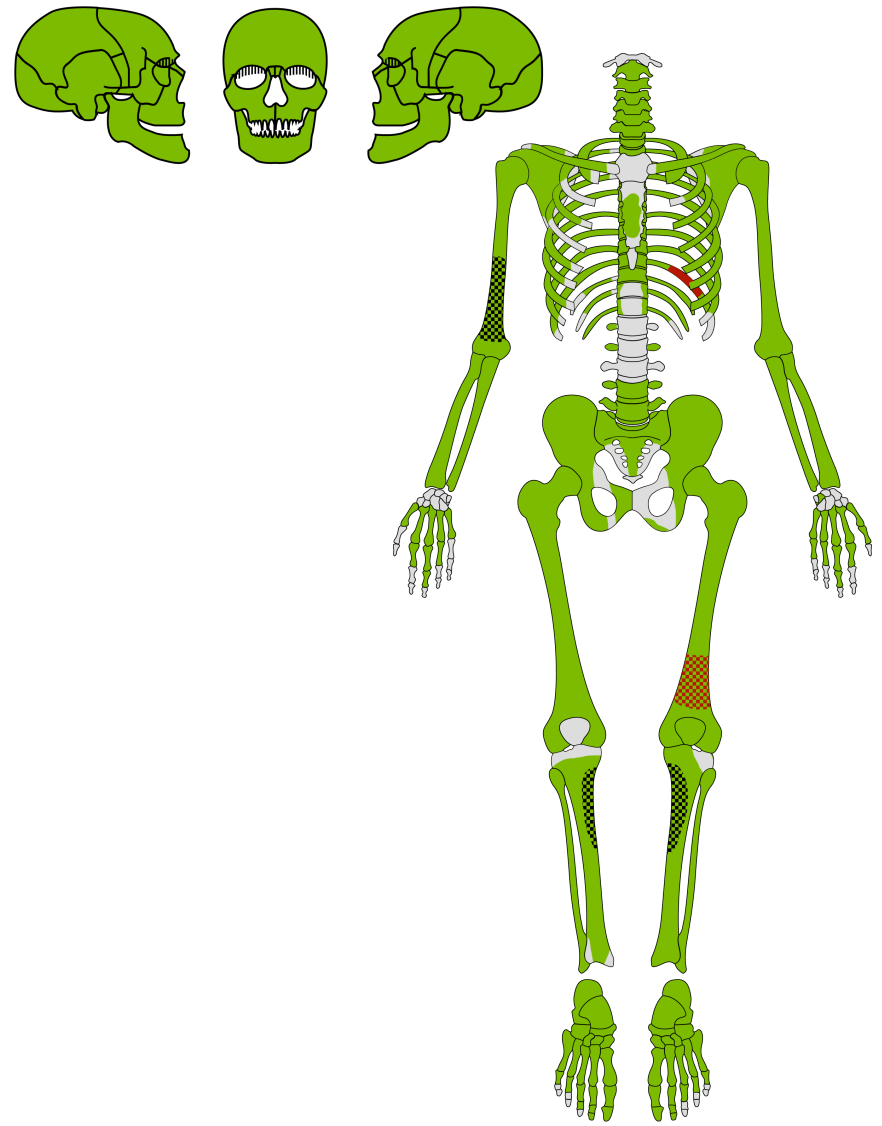

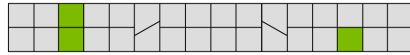

Paso a Desnivel  
Box 133 Burial 49

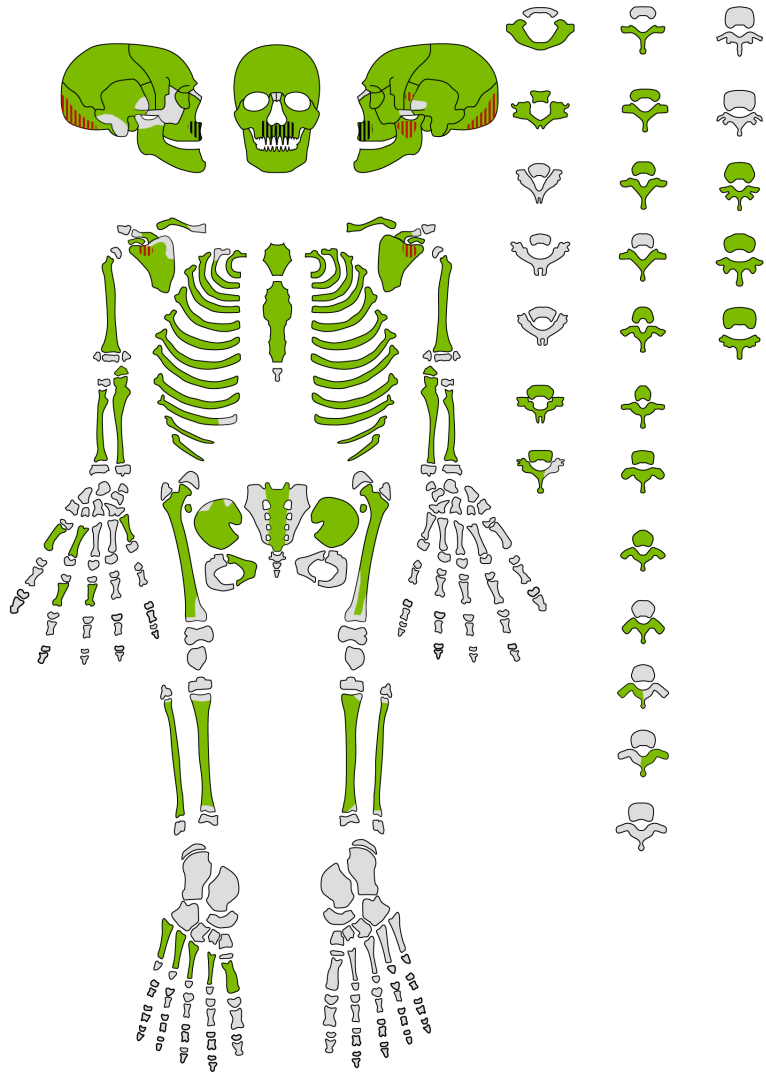

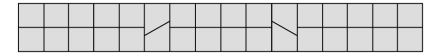

Paso a Desnivel  
Box 133 Burial 50A

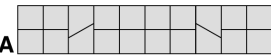

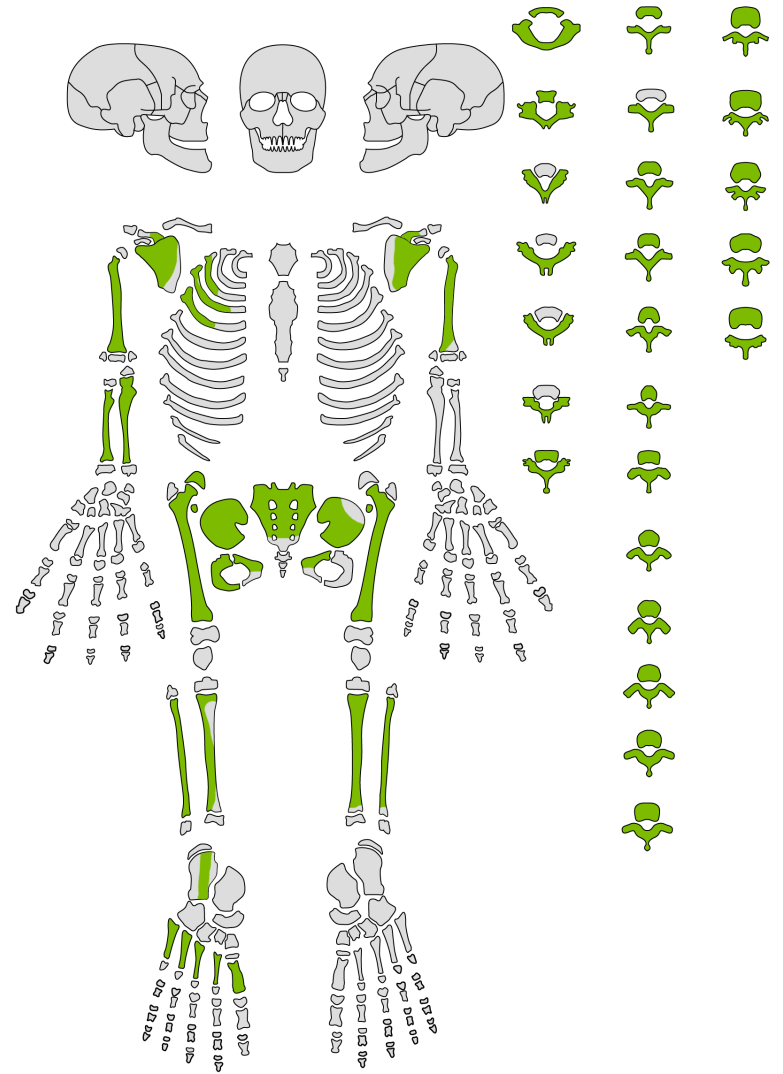

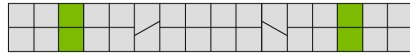

Paso a Desnivel  
Box 133 Burial 50B



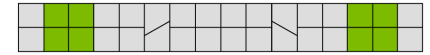

Paso a Desnivel  
Box 133 Burial 51



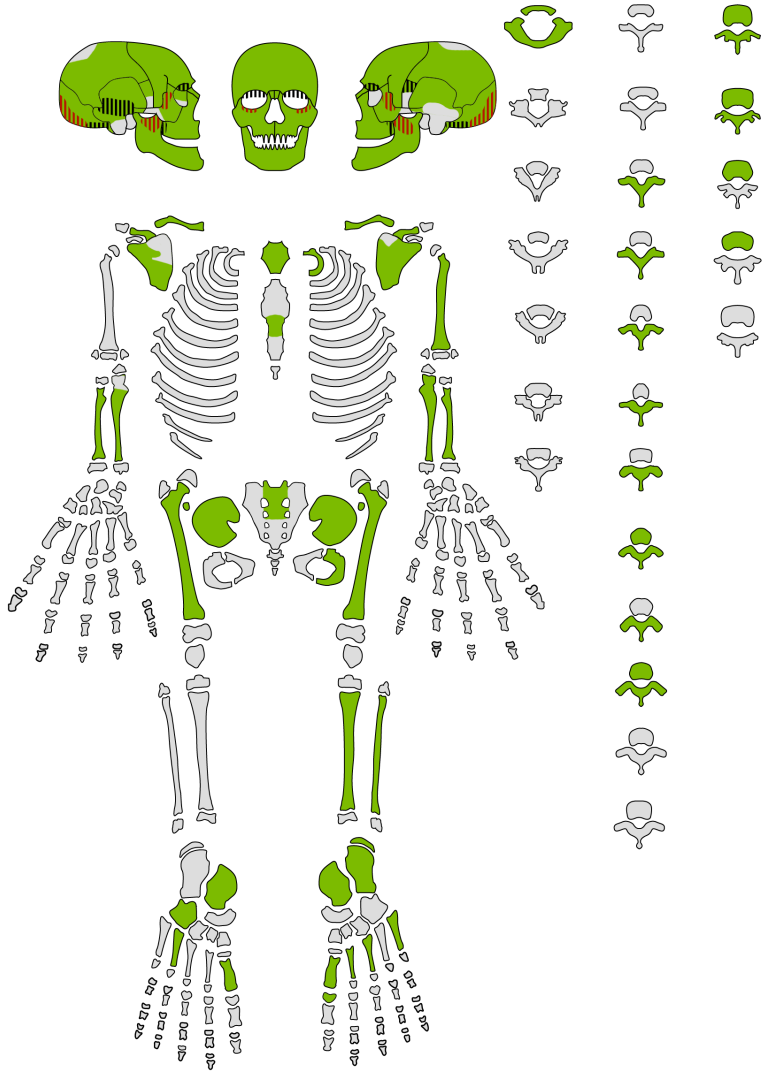

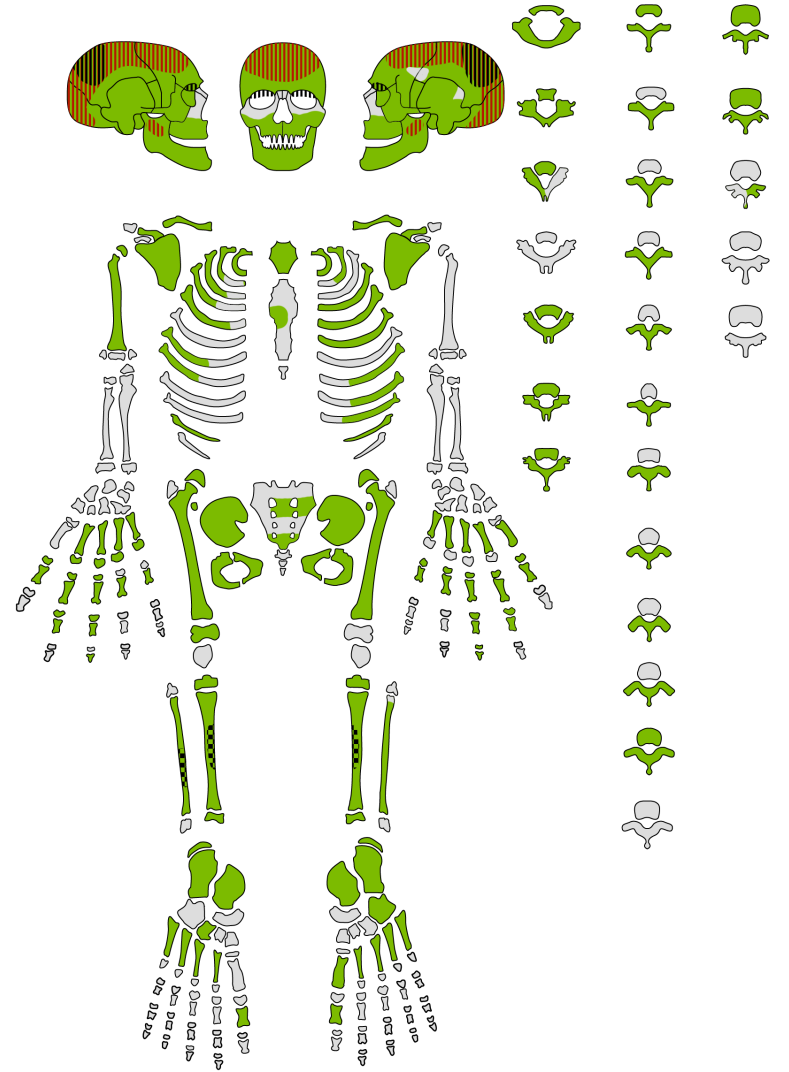

Paso a Desnivel  
Box 134 Burial 52

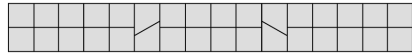

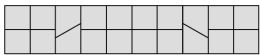

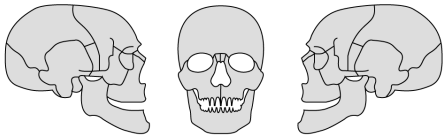

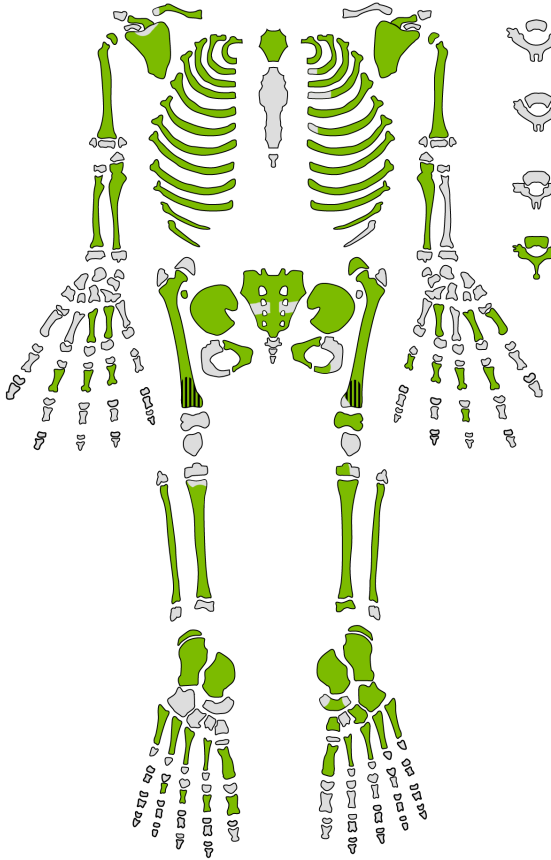

Paso a Desnivel  
Box 134 Burial 53\_1

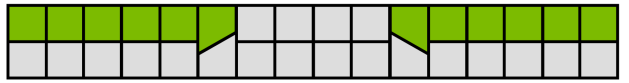

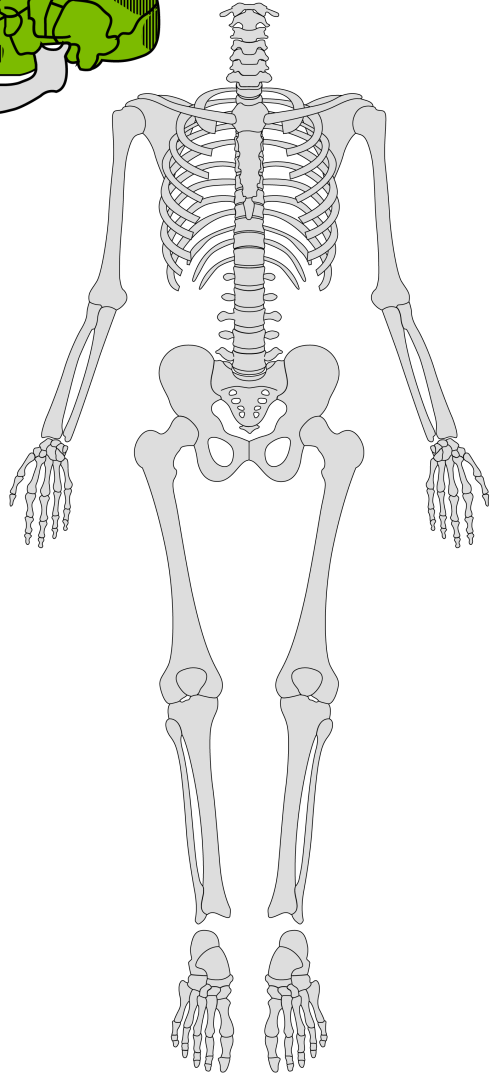

Paso a Desnivel  
Box 134 Burial 53

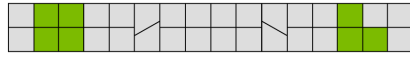

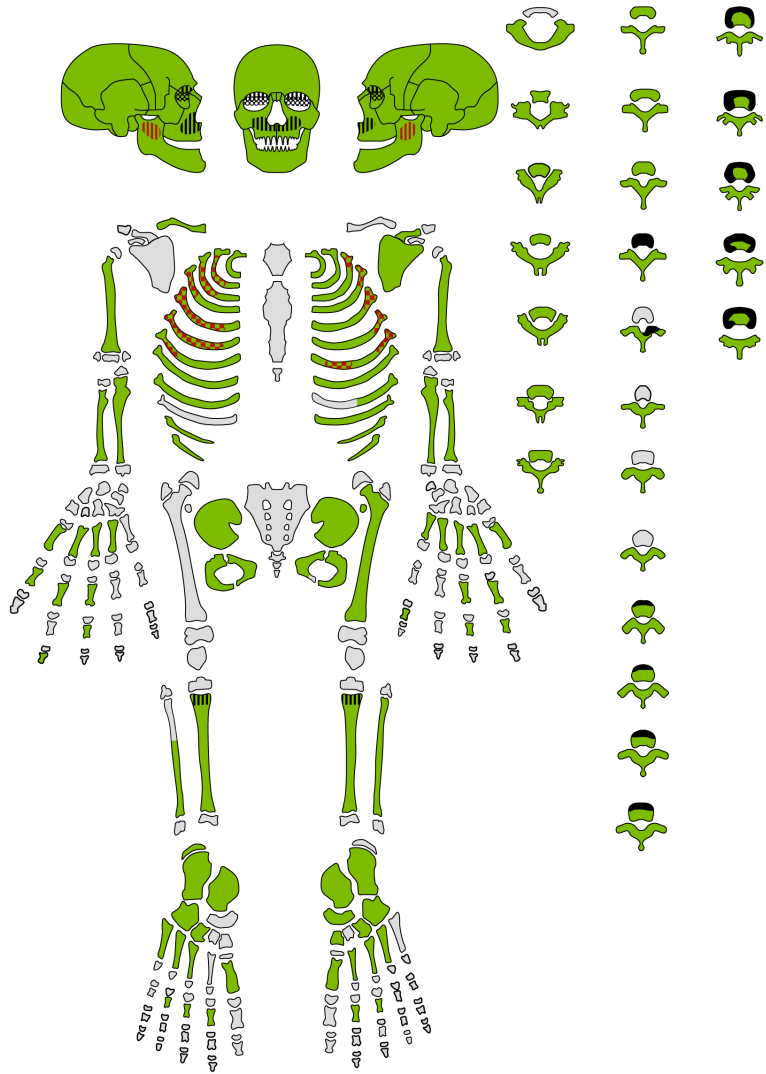

Paso a Desnivel  
Box 135 Burial 54

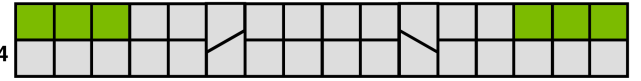

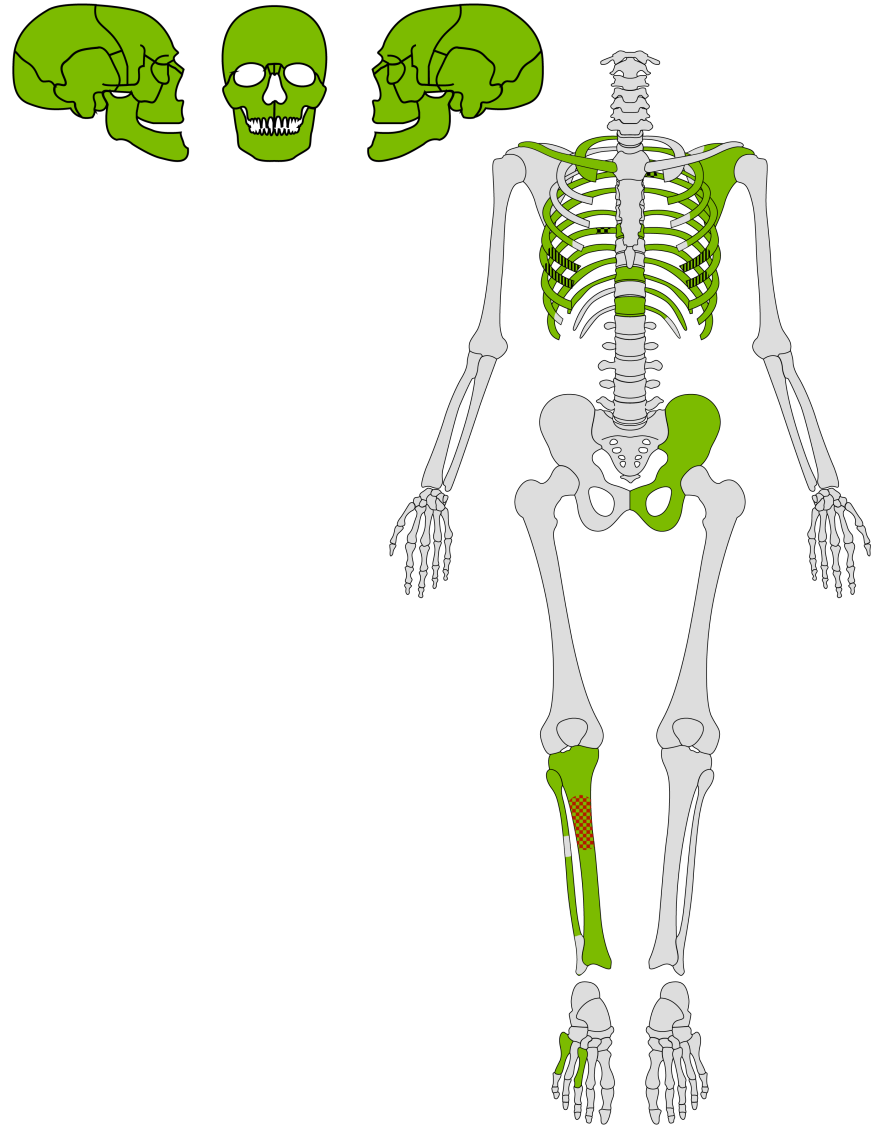

Paso a Desnivel  
Box 135 Burial 55



Paso a Desnivel  
Box 136 Burial 57



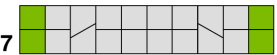

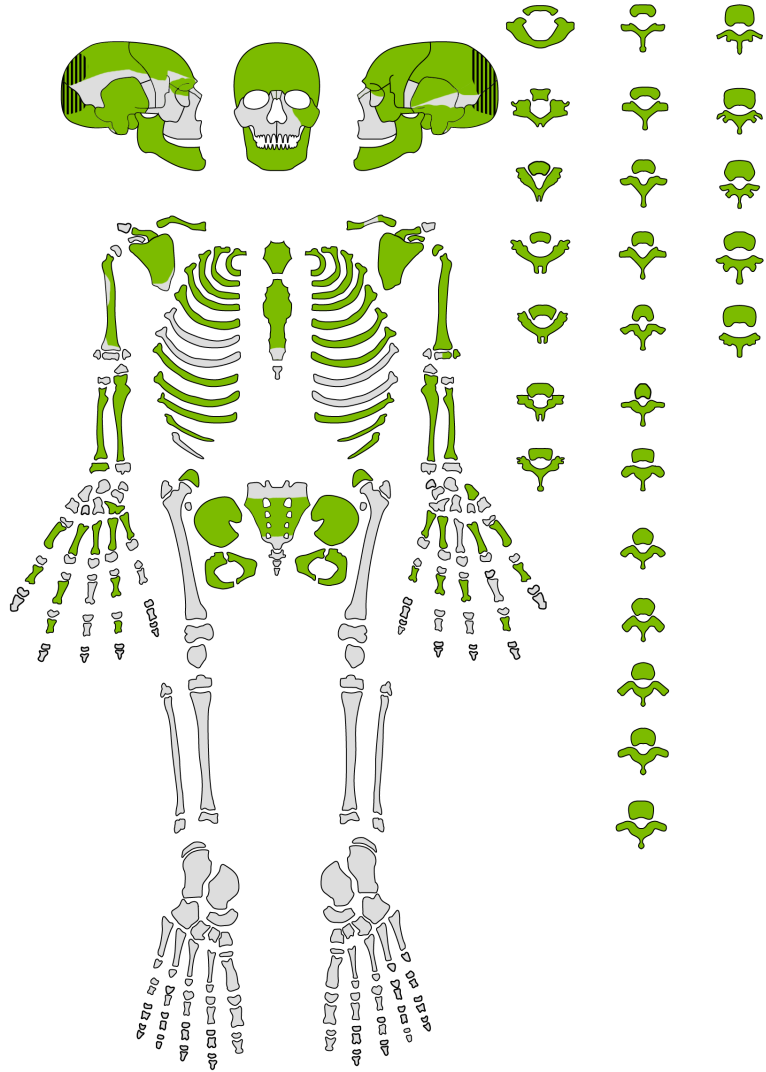

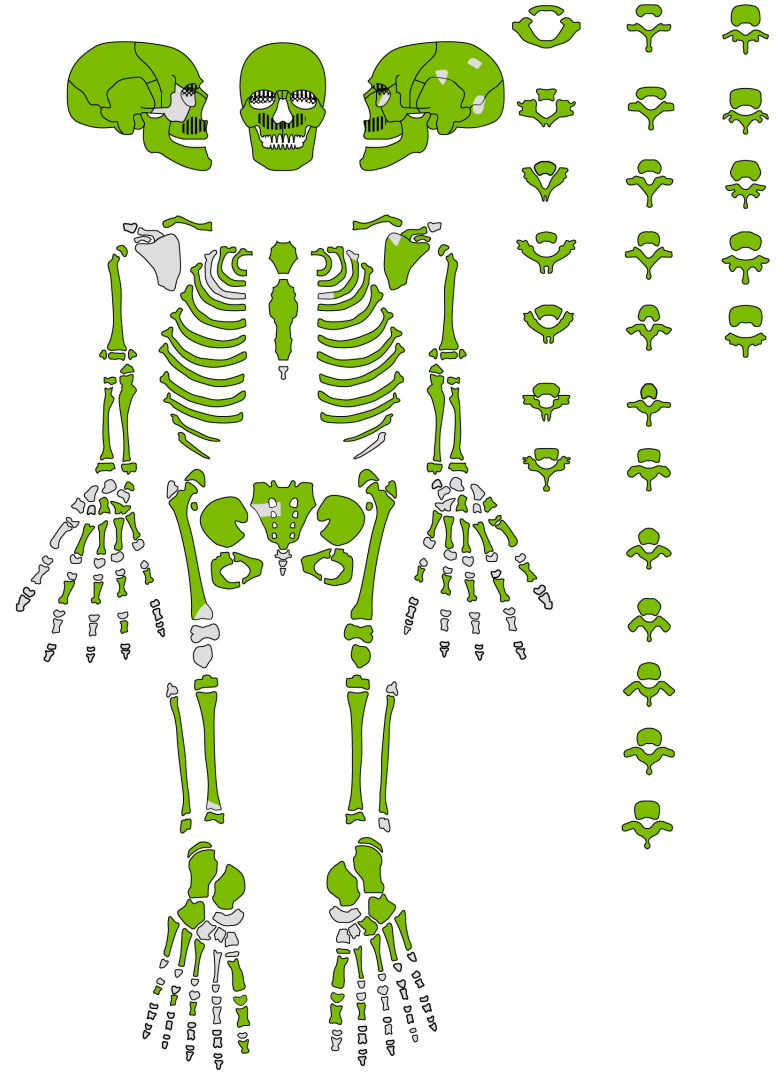

Paso a Desnivel  
Box 137 Burial 58

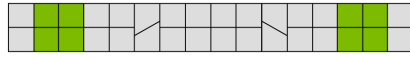

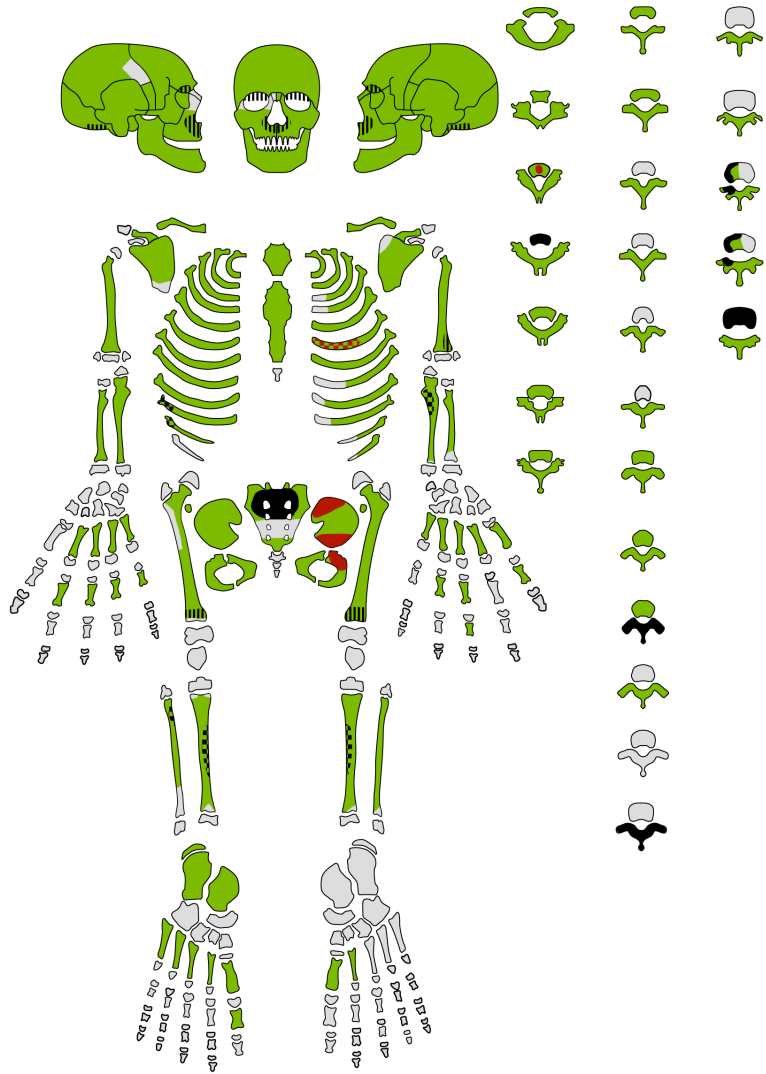

Paso a Desnivel  
Box 137 Burial 59

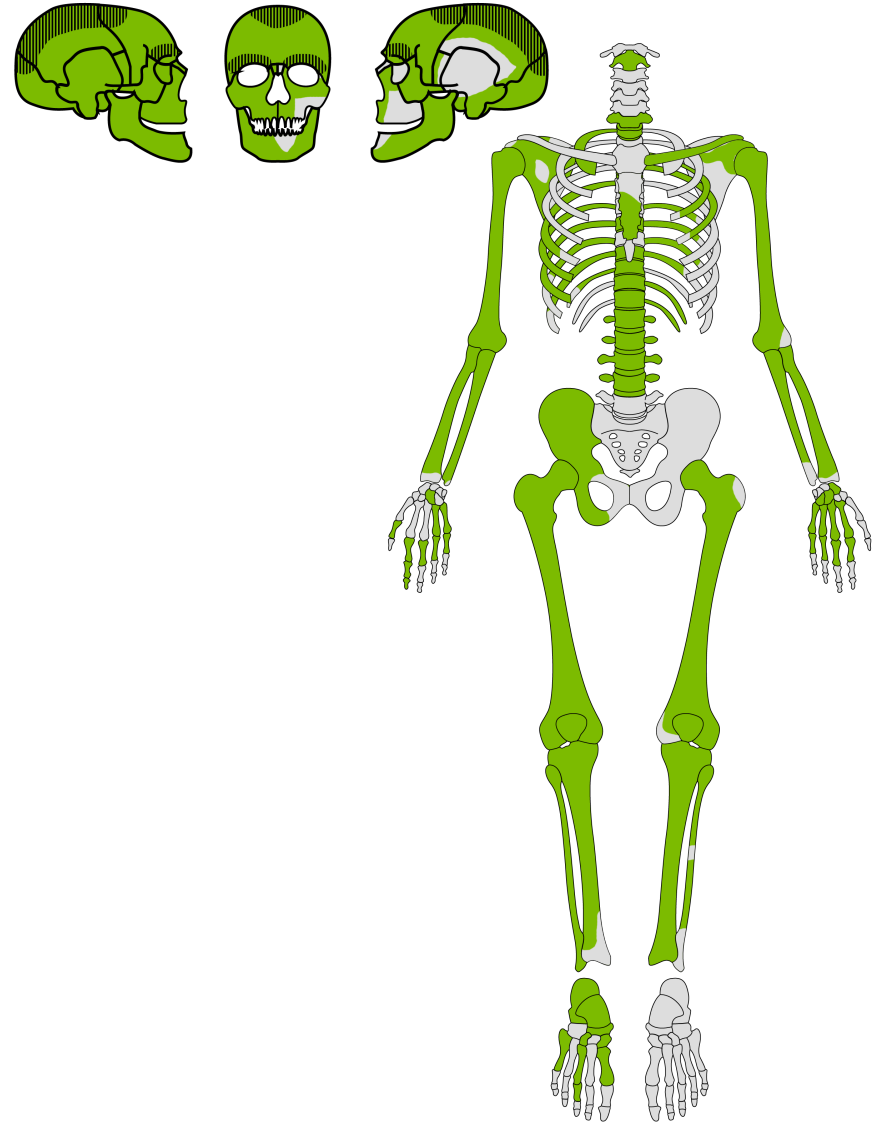

Paso a Desnivel  
Box 139 Burial 63



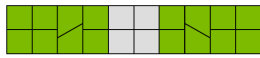

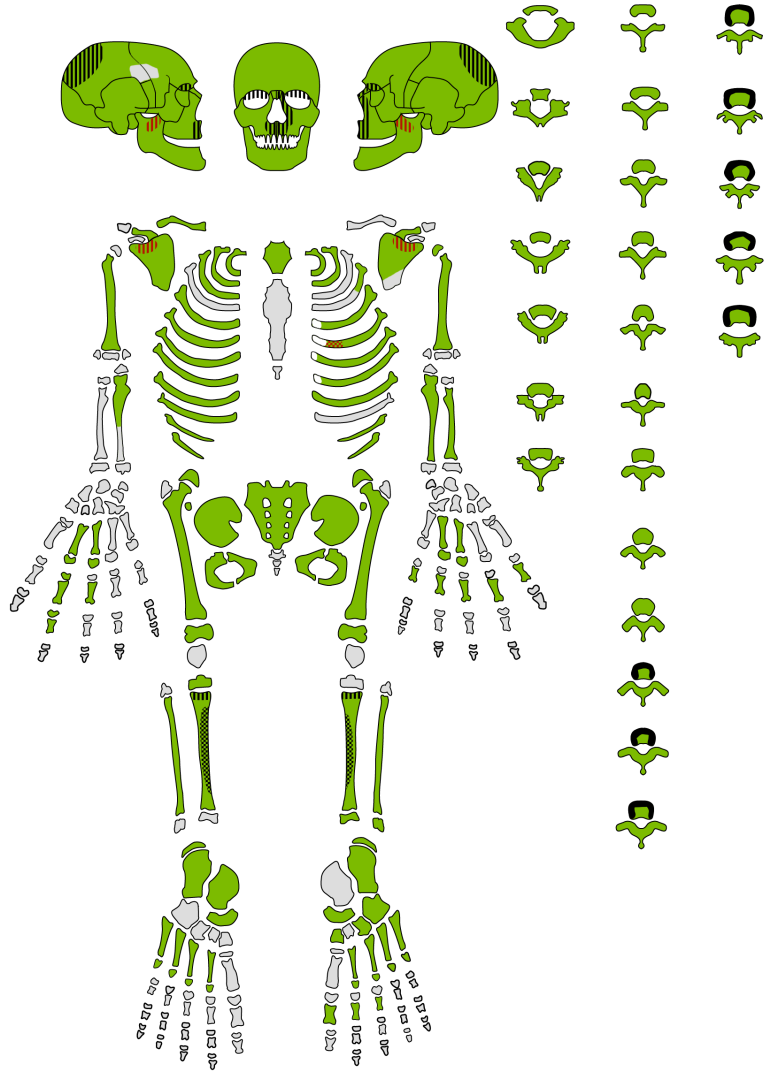

Paso a Desnivel  
Box 139 Burial 64

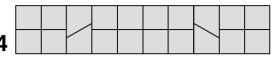

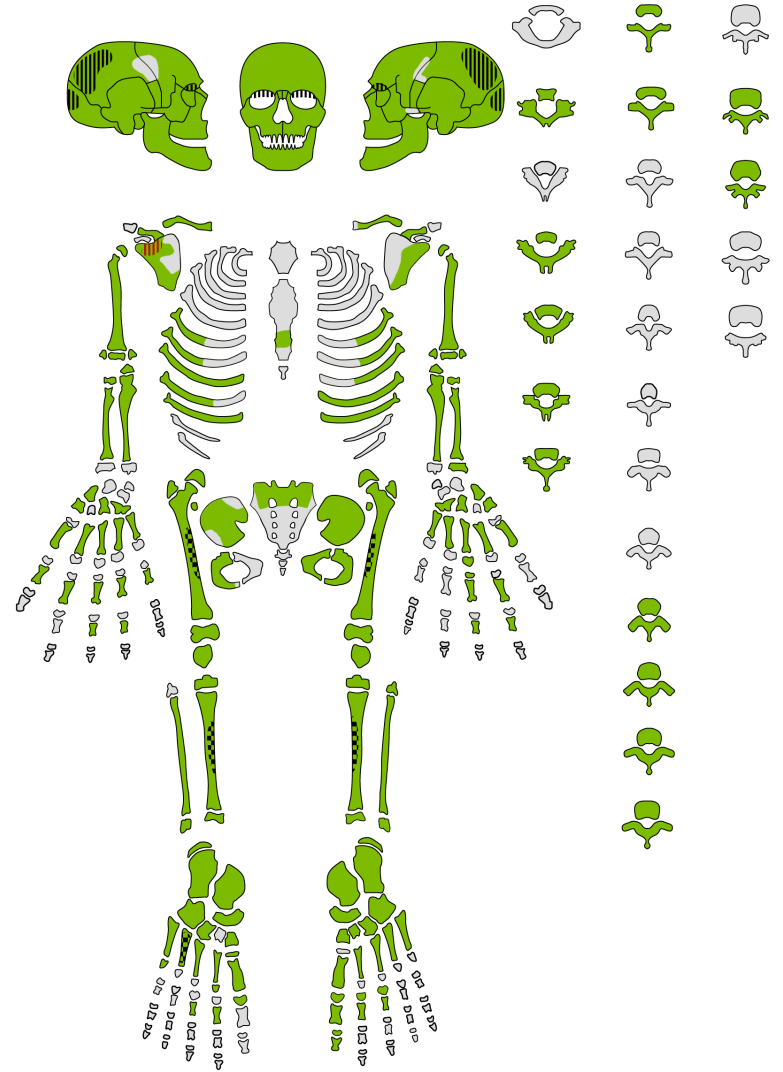

Paso a Desnivel  
Box 140 Burial 65bis

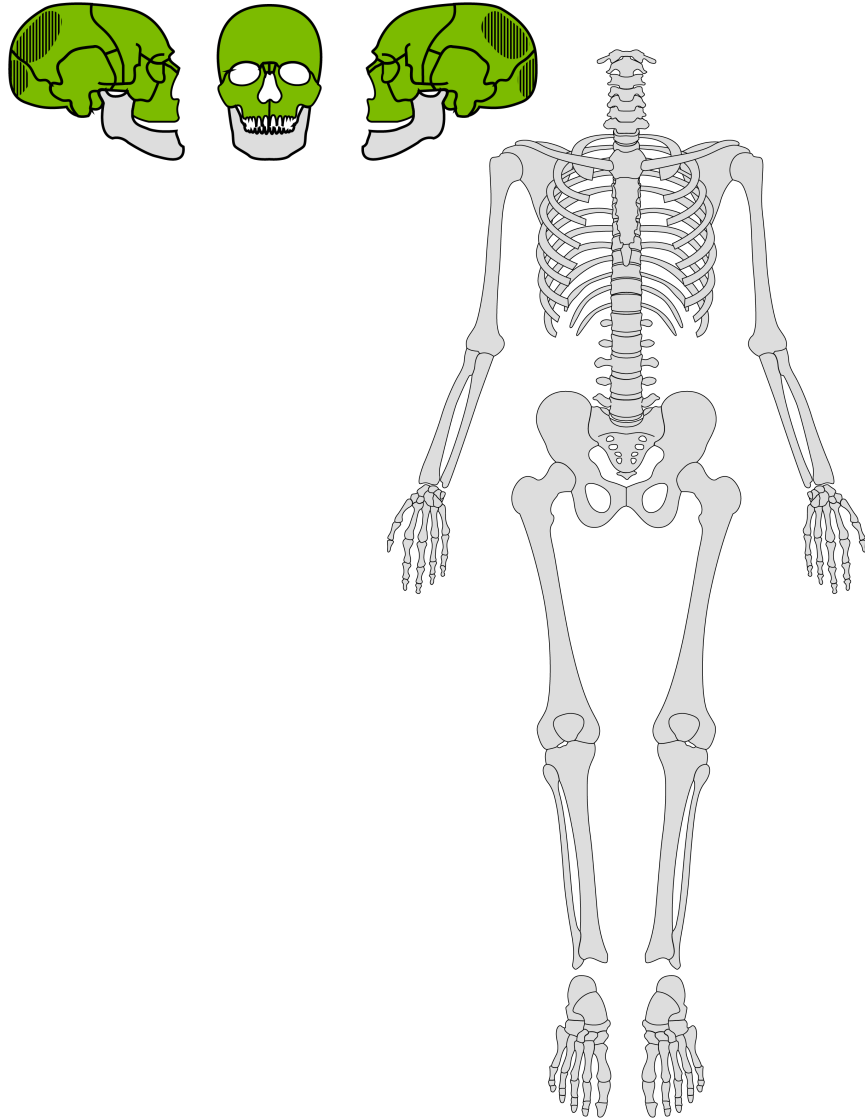

Paso a Desnivel  
Box 140 Burial 65

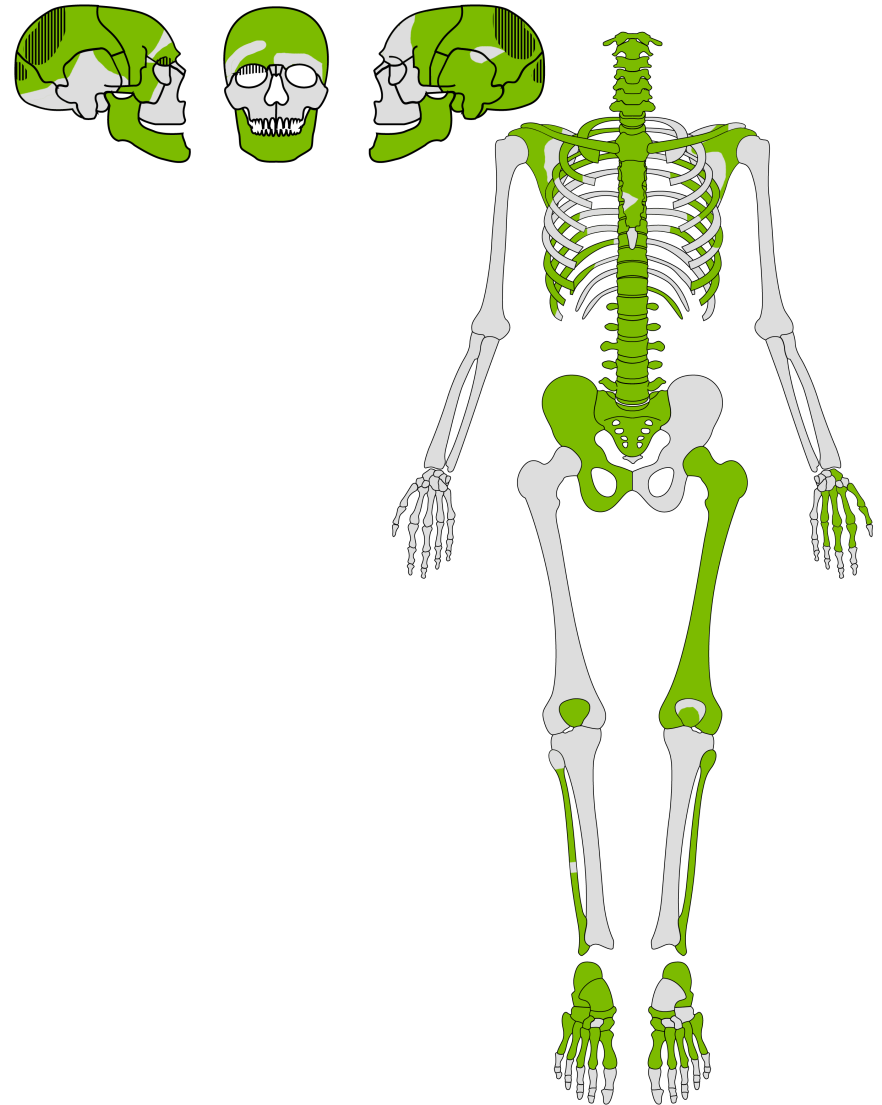

Paso a Desnivel  
Box 141 Burial 66

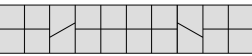

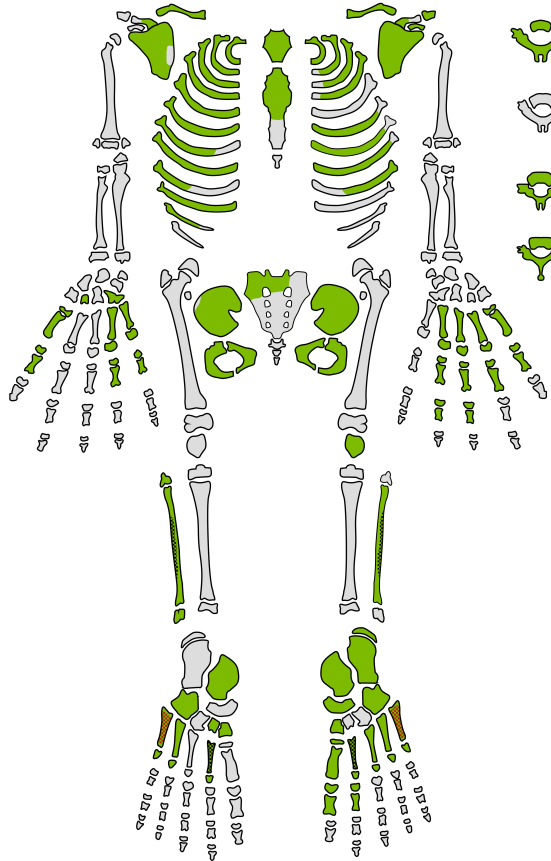

Paso a Desnivel  
Box 141 Burial 67

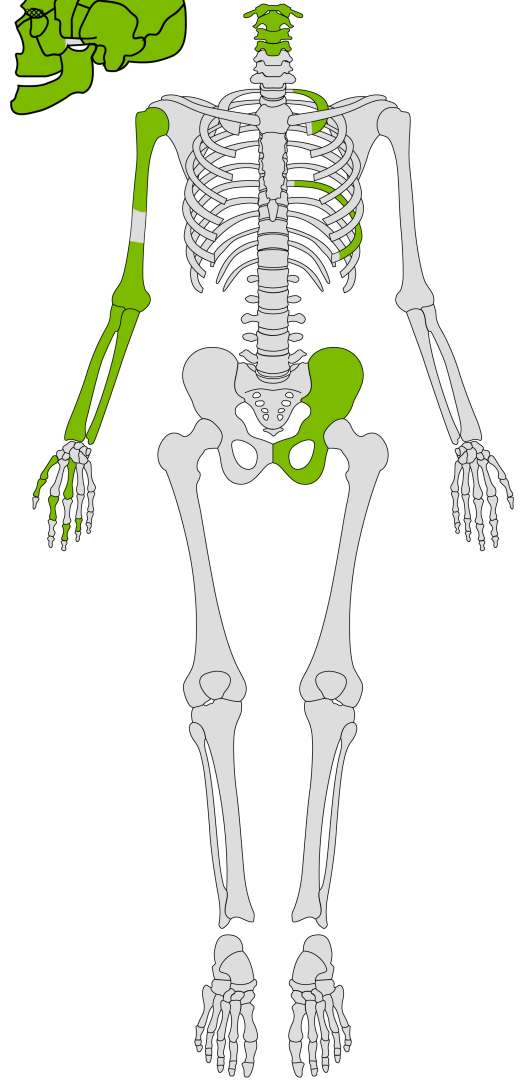

Paso a Desnivel  
Box 142 Burial 69



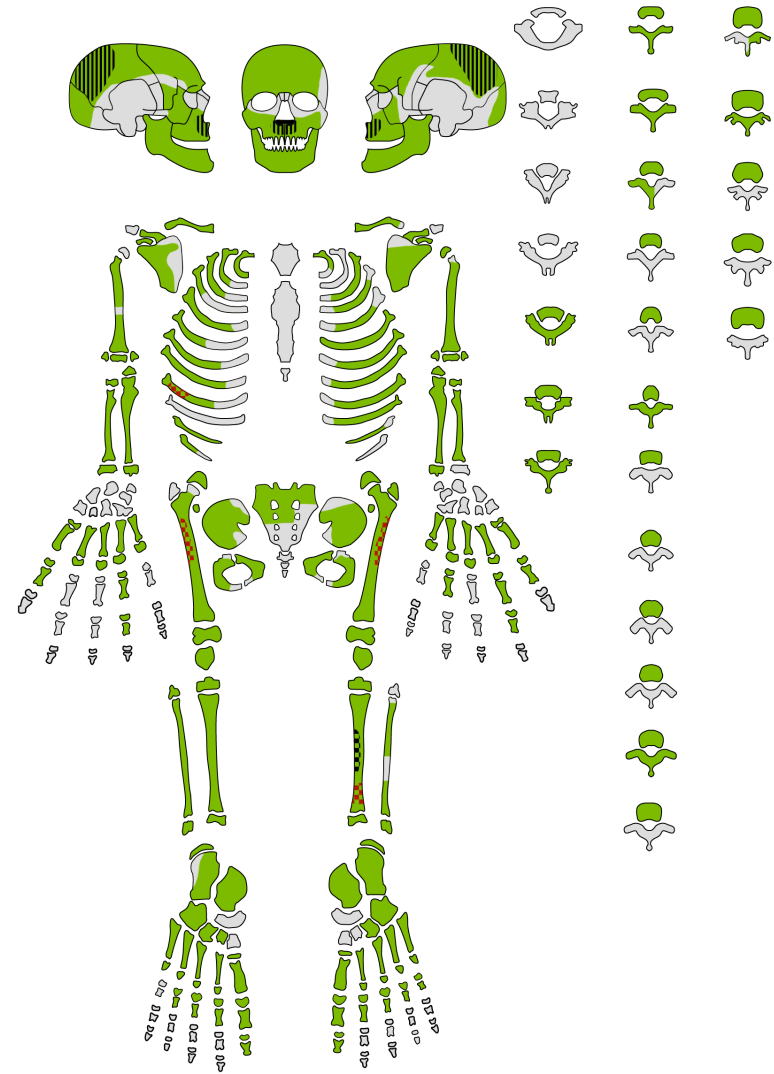

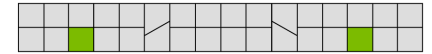

Paso a Desnivel  
Box 143 Burial 70





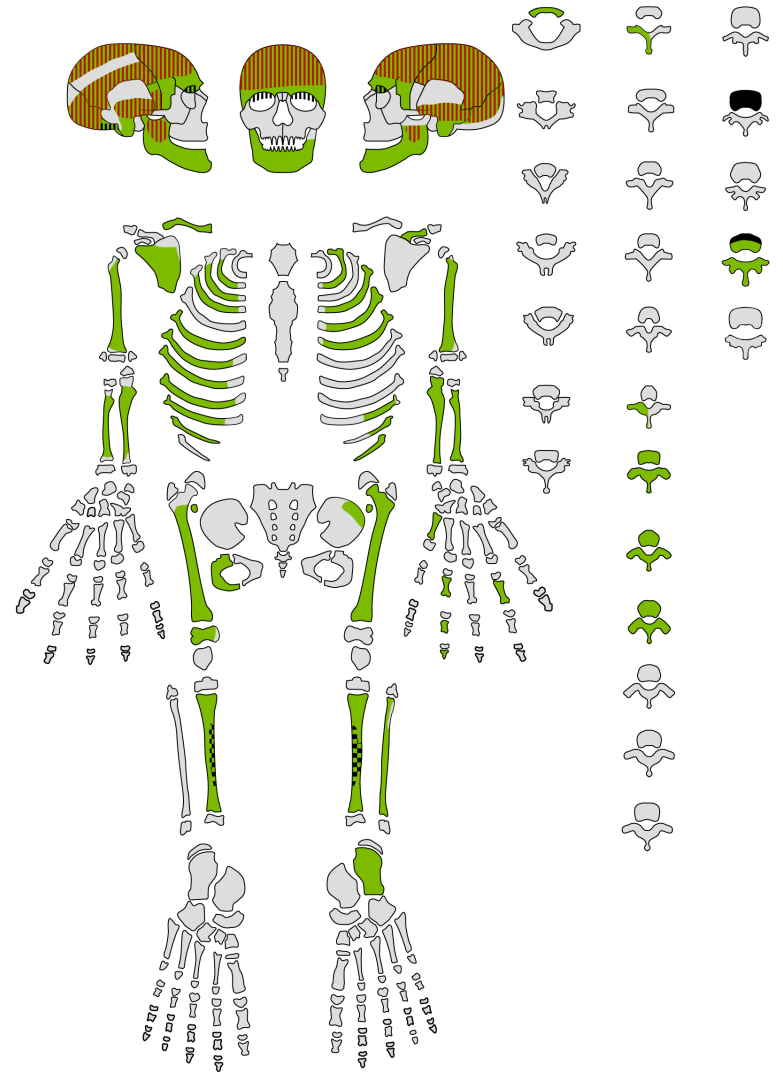

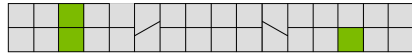

Paso a Desnivel  
Box 143 Burial 71

